

ISSN: IJCMI Volume 1 • Issue 2 • 1000120

January, 2014

http://dx.doi.org/10.4172/ijcmi.1000120

## **Clinical Image**

Title: Echinococcal cyst

Gaya Spolverato and Timothy M. Pawlik Johns Hopkins Hospital, Baltimore, USA

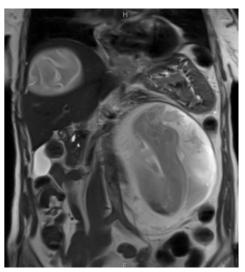

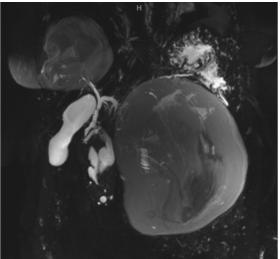

An 83 year old female with a history of echinococcal cyst diagnosed in 2006 in Bangladesh presented with abdominal pain. MRI/MRCP revealed a large hepatic cyst with multiple internal septations comprising most of segments 7 and 8 of the liver measuring  $9.3 \times 9.5 \times 8.8$  cm in AP by transverse by craniocaudal dimension. An additional hepatic cyst with internal heterogeneous material and septations within segments 2 and 3 of the liver and extending inferiorly to the mid abdomen at the level of the iliac bifurcation measuring  $13.0 \times 15.8 \times 18.3$  cm in in the transverse by craniocaudal dimension was identified (Figure). The findings were consistent with hydatid disease. The patient was treated with albendazole. Because the lesions were deemed not amenable to PAIR (puncture, aspiration, injection and re-aspiration), the patient was subsequently taken to the operating room for surgical enucleation of the lesions.