

Medical Image

Title: A Rare Technical Error about Angiocath Placement in an Old Patient with Recent Cerebrovascular Accident

Reza Bidaki*

Department of Psychiatry, Shahid Sadoughi University of Medical Sciences, Yazd, Iran

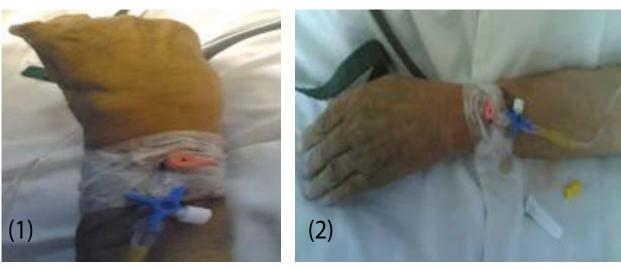

Figure 1: Medical error.

Figure 2: Improper insertion position of angiocath as a medical error

Keywords: Angiocath; Medical error; Woman

This rare condition is a technical error that a nurse is inserted as mistaken and reverse an angiocath for a old woman with recent CVA.

A 65 year-old woman with history of recent CVA, The angiocath is implicated and hold as reverse and mistaken for her.