

Clinical Image

Title: Abdominal Wall Defect

Fabio Quijano and Dr. Maria Monica Rey

Gynecology, Obstetrics and Human Reproduction, Hospital Universitario Fundación Santa Fe de Bogotá



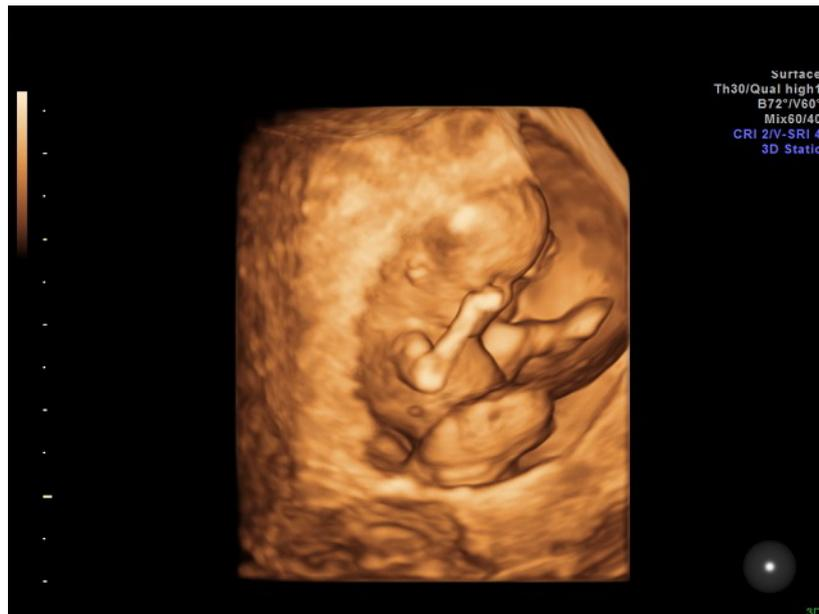

Ultrasound at 11 weeks of gestation demonstrating abdominal wall defect – omphalocele containing part of stomach and liver, half of the body in the pelvic cavity, right lower limb amputated, short umbilical cord about 5mm exam. Picture compatible with Body Stalk anomaly.