

**Title: Angle CI: III Malocclusion, Sever Anterior Crowding and Open Bite, with Posterior Cross Bite and Open Bite Bilaterally**

**Amal H. Abuaffan\***

*Department of Orthodontic, Pedodontics and Preventive Dentistry, University of Khartoum, Sudan*



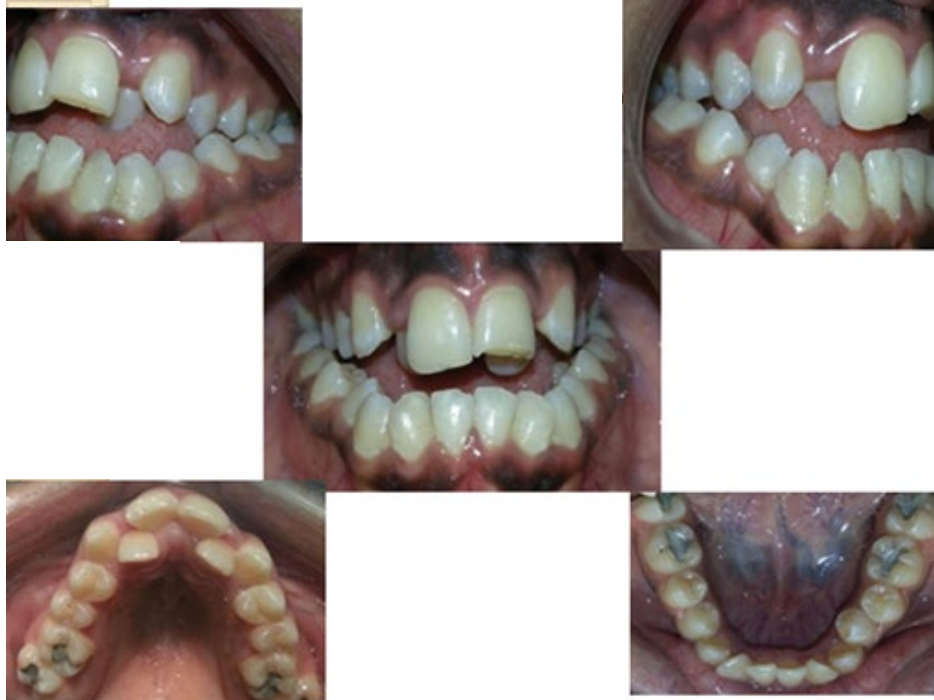

Intra oral view for 16 years old Sudanese girl:

Sever crowding upper and lower jaws.

Sever anterior and posterior open bite, contact only in single molar tooth.

---

\*Corresponding author: Amal H. Abuaffan, Department of Orthodontic, Pedodontics and Preventive Dentistry, University of Khartoum, Sudan, Tel: 00249912696035; E-mail: [amalabuaffan@yahoo.com](mailto:amalabuaffan@yahoo.com)

Copyright: © 2015 Abuaffan AH. This is an open-access article distributed under the terms of the Creative Commons Attribution License, which permits unrestricted use, distribution, and reproduction in any medium, provided the original author and source are credited.