

Clinical Image

Title: Bilateral Symmetrical Supernumerary Teeth

Amal H Abuaffan*

Faculty of Dentistry, University of Khartoum, Sudan

Frontal View



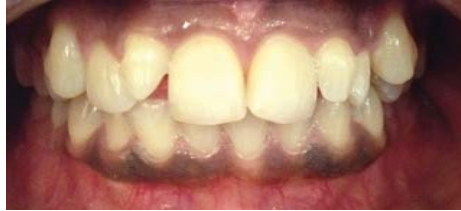

Left side



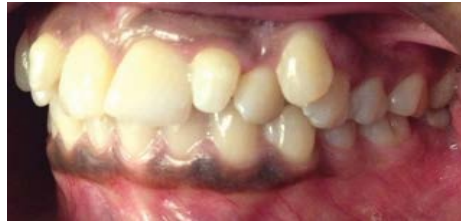

Right side



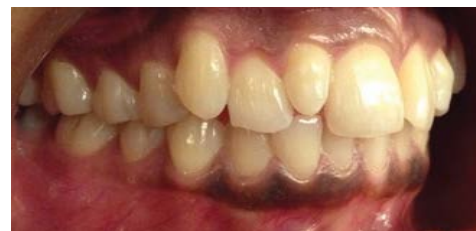

Twenty three old Sudanese female with symmetrical bilateral supernumerary teeth