

Clinical Image

## Diagnosis of Bullous Pemphigoid by Haematoxylin and Eosin Staining

Madeeha Subhan<sup>1\*</sup> and Waleed Sadiq<sup>2</sup>

<sup>1</sup>Capital Hospital Islamabad, Pakistan

<sup>2</sup>Department of Medicine, Shifa International Hospital, Pakistan



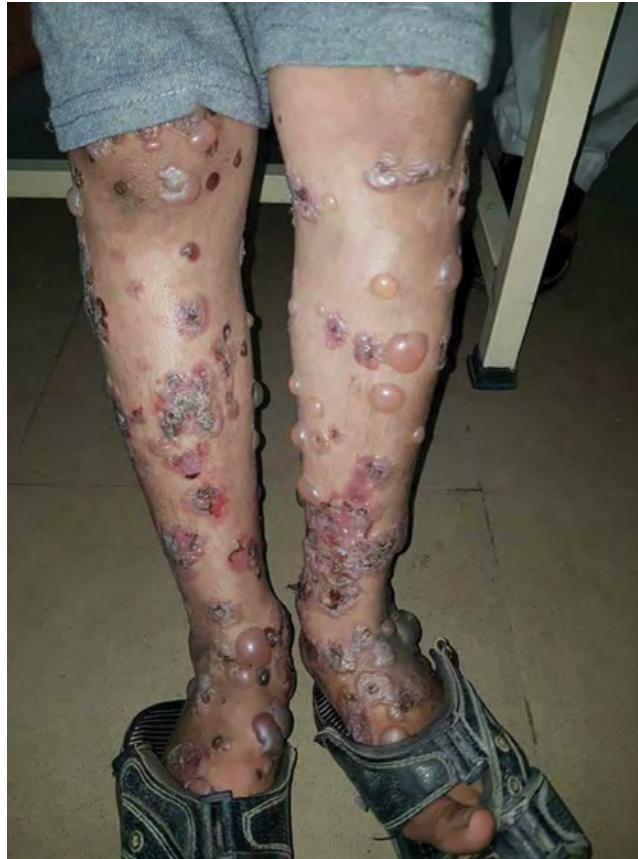

**Figure 1:** Bullous pemphigus.

### Clinical Image

A 9 year old boy presented to the emergency department with blisters and bullae all over the body. On examination Nikolsky sign was negative. H&E staining and immunofluorescence was done and it turned out to be bullous pemphigus.

---

\*Corresponding author: Madeeha Subhan, Capital Hospital Islamabad, Pakistan, Tel: +92-51-9221334-9; E-mail: [madeehas99@gmail.com](mailto:madeehas99@gmail.com)

Citation: Subhan M, Sadiq W (2017) Diagnosis of Bullous Pemphigoid by Haematoxylin and Eosin Staining. *Int J Clin Med Imaging* 4: 588. doi:[10.4172/2376-0249.1000588](https://doi.org/10.4172/2376-0249.1000588)

Copyright: © 2017 Subhan M, et al. This is an open-access article distributed under the terms of the Creative Commons Attribution License, which permits unrestricted use, distribution, and reproduction in any medium, provided the original author and source are credited.

---