

# International Journal of Clinical & Medical Imaging



ISSN : 2376-0249 Volume 2 • Issue 2• 1000282 February, 2015 http://dx.doi.org/10.4172/2376-0249.1000282

# **Clinical Image**

## **Title:** Heerfordt's Syndrome

#### Andreani A\* and Cappiello G

Department of Respiratory Diseases, Azienda USL Modena, Azienda USL, Modena, Italy

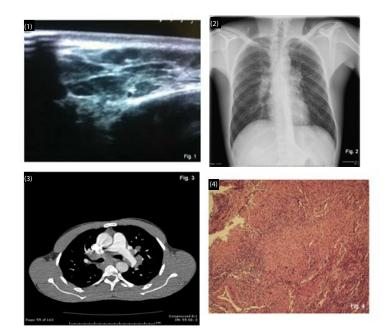

Figure 1: ultrasonography of the parotid glands.
Figure 2: The chest radiograph.
Figure 3: computed tomography.
Figure 4: Pathological tissue demonstrated the presence of non-caseating granulomas without necrosis.

A 35-year-old ex-smoker varnisher man presented at our attention for a few days history of left thoracic pain, low-grade fever, asthenia, swelling of both parotid glands and dry eyes. Once excluded cardiac diseases, we performed physical examination which only revealed enlargement of both parotid glands (this was also confirmed from ultrasonography of the parotid glands; (Figure 1) and bloodshot eyes (with uveitis, as stated by the Ophthalmologist). The chest radiograph (Figure 2) showed the presence of bilateral hilar lyphoadenopathy. We so performed computed tomography of the thorax which confirmed the presence of lymphoadenopathy in paratracheal, subcarinal and hylar station associated with bilateral interstitial tickening of lung parenchyma (Figure 3).

We performed bronchoscopy with transbronchial needle aspiration (TBNA) (using a histologic 19 G needle) in subcarinal station (station number 7 according to IASCL lymph node map) and in right interlobar station (station R11). Pathological tissue demostrated the presence of non-caseating granulomas without necrosis (Figure 4). He was given a diagnosis of Heerfordt's syndrome, a rare form of sarcoidosis (present only in 6% of the cases of sarcoidosis) charactherized by the presence of enlargement of the parotid gland associated with major symptoms as uveitis, facial paralysis (absent in our case) or fever [1,2]. He was started on 50 mg of prednisone daily, and at follow-up 15 days later, he was completely asymphtomatic (and the swelling and bloodshot eyes resolved).

### References

- 1. Dua A, Manadan A (2013) Images in clinical medicine. Heerfordt's syndrome, or uveoparotid fever. NEJM 369: 458
- Fischer T (2002) Diagnosis of Heerfordt's syndrome by state-of-the-art ultrasound in combination with parotid biopsy: a case report. Eur Radiol 12: 134-137

\*Corresponding author: Andreani A, Azienda USL Modena, Department of Respiratory Diseases, Modena, Italy, Tel: +39-347/0381277; Fax: +39-0535/602538; E-mail: alessandreani@yahoo.it **Copyright:** © 2014 Andreani A. This is an open-access article distributed under the terms of the Creative Commons Attribution License, which permits unrestricted use, distribution, and reproduction in any medium, provided the original author and source are credited.