

**Title: Hypercementosis Roots of All Upper and Lower Second Premolars**

**Amal H. Abuaffan\***

*Department of Orthodontic, Pedodontics and Preventive Dentistry, University of Khartoum, Sudan*

Multiple hypercementosis in the roots of the four second permanent premolars



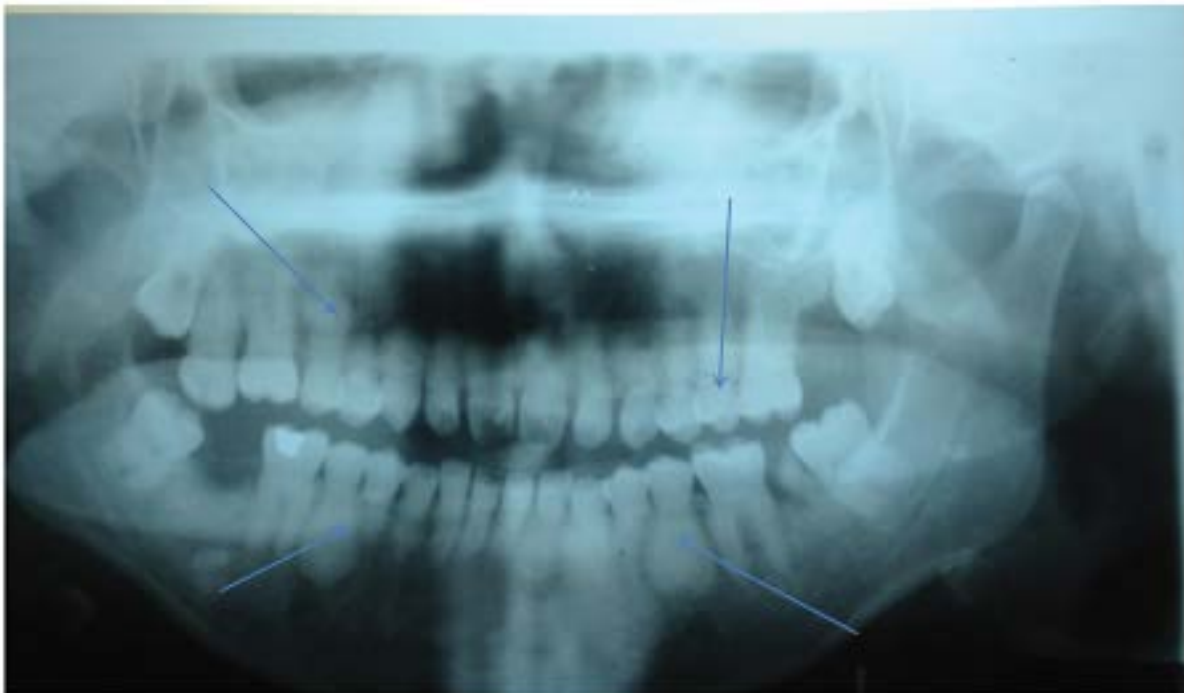

Orthopantomogram for 25 years old Sudanese male with hypercementosis in the region of upper and lower second premolars.

---

\*Corresponding author: Amal H. Abuaffan, Department of Orthodontic, Pedodontics and Preventive Dentistry, University of Khartoum, Sudan, Tel: 00249912696035; E-mail: [amalabuaffan@yahoo.com](mailto:amalabuaffan@yahoo.com)

Copyright: © 2015 Abuaffan AH. This is an open-access article distributed under the terms of the Creative Commons Attribution License, which permits unrestricted use, distribution, and reproduction in any medium, provided the original author and source are credited.