

International Journal of **Clinical & Medical Imaging**



Volume 2 • Issue 1• 1000273 January, 2015 http://dx.doi.org/10.4172/2376-0249.1000273

Clinical Image

Title: Intra Muscular Gasoline Injection - A Rare Plan for Suicide; Clinical Image

Hamid Owliae¹ and Reza Bidaki^{2*}

¹Shahid Beheshti hospital of Taft, Shahid Sadoughi of Yazd University of Medical Sciences, Yazd, Iran ²Research Centers of Addiction and Behavioral Sciences, Shahid Sadoughi of Yazd University of Medical Sciences, Yazd, Iran



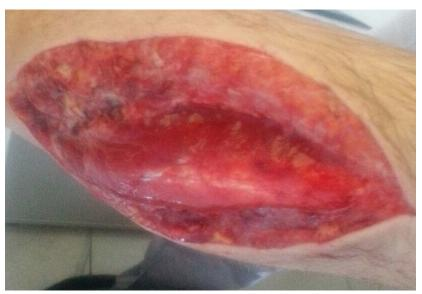

Figure 1: Suicide attempt by gasoline as intra muscular and subcutaneous in ante-cubits area.

Suicide attempt by Gasoline as intra muscular and subcutaneous is very rare. A 17 year-old boy injected gasoline via this plan. Finally, He was a patient with Necrotizing fasciitis.

*Corresponding author: Bidaki R, Research Center of Addiction and Behavioral Sciences, Shahid Sadoughi of Yazd University of Medical Sciences, Yazd, Iran, Tel: 98-3532633555; Fax: (+98) 3532633555; E-mail: Reza Bidaki@yahoo.com

Copyright: © 2014 Owliae et al. This is an open-access article distributed under the terms of the Creative Commons Attribution License, which permits unrestricted use, distribution, and reproduction in any medium, provided the original author and source are credited.