

Clinical Image

Title: Multiple Supernumerary Teeth

Amal H Abuaffan*

Faculty of Dentistry, University of Khartoum, Sudan



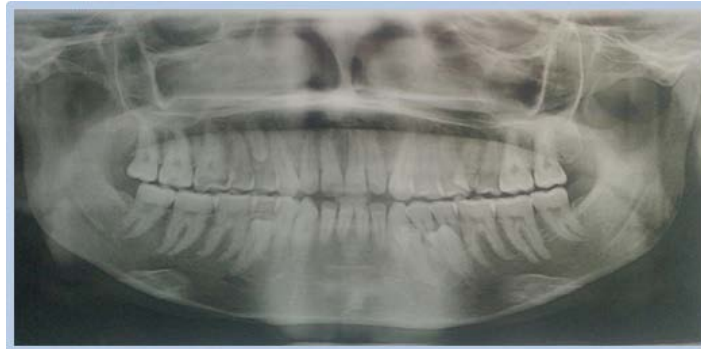

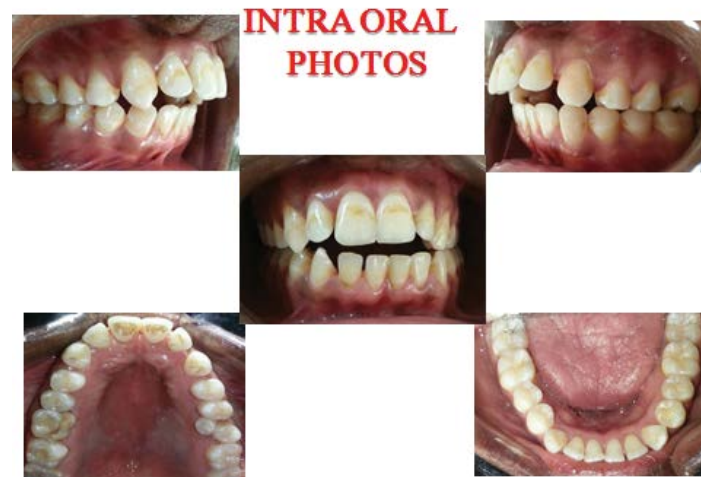

In the right side: one upper and one lower impacted supernumerary tooth.

In the left side one upper and two lower impacted supernumerary teeth.

In the left side two supernumerary teeth erupted resemble first and second premolars.

And the upper left lateral incisor congenitally missing.