

International Journal of Clinical & Medical Imaging



ISSN : 2376-0249 Volume 2 • Issue 7• 1000347 July, 2015 http://dx.doi.org/10.4172/2376-0249.1000347

Clinical Image

Title: Open Bite and Crowding

Amal H Abuaffan*

Faculty of Dentistry, University of Khartoum, Sudan











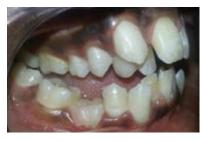

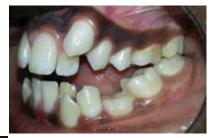

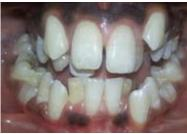

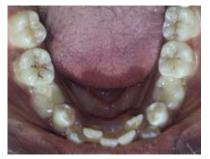

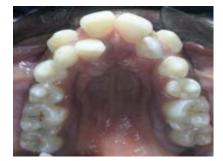

Sudanese Female 15 years old with anterior open bite and crowded upper and lower anterior segment:

- -Open bite, contact only at the second permanent molar.
- Retained deciduous second molars both right and left side.

*Corresponding author: Abuaffan AH, Head of the Department, Faculty of Dentistry University of Khartoum, Sudan, Tel: 00249912696035; E-mail: amalabuaffan@yahoo.com **Copyright:** © 2015 Abuaffan AH. This is an open-access article distributed under the terms of the Creative Commons Attribution License, which permits unrestricted use, distribution, and reproduction in any medium, provided the original author and source are credited.