

International Journal of Clinical & Medical Imaging



ISSN : 2376-0249 Volume 2 • Issue 6• 1000339 June, 2015

http://dx.doi.org/10.4172/2376-0249.1000339



Amal H Abuaffan*

Title: Retain Deciduous Teeth

Faculty of Dentistry, University of Khartoum, Sudan E-mail: amalabuaffan@yahoo.com • This is a case study of 15 years old Sudanese boy came to orthodontic clinic with multiple deciduous milk teeth which should be shed off when he was 8 years old.

Frontal view

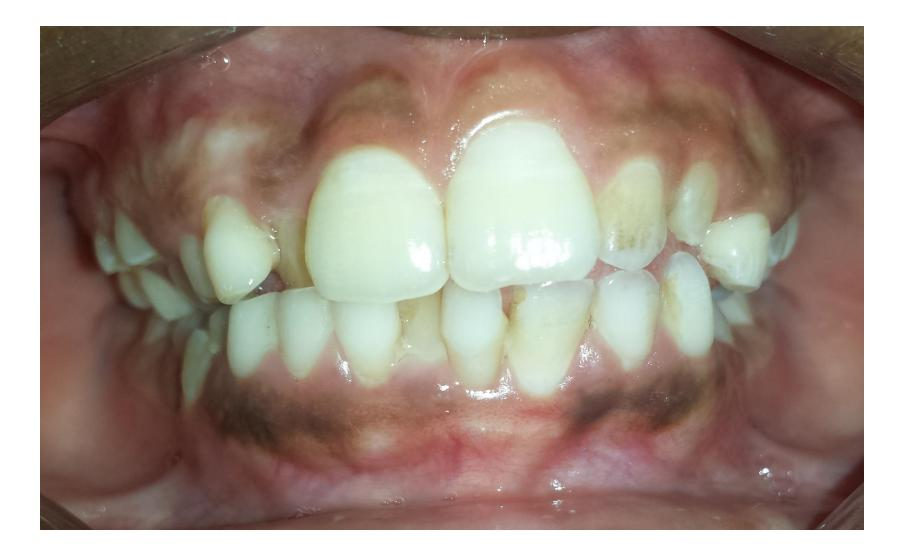

Right side view

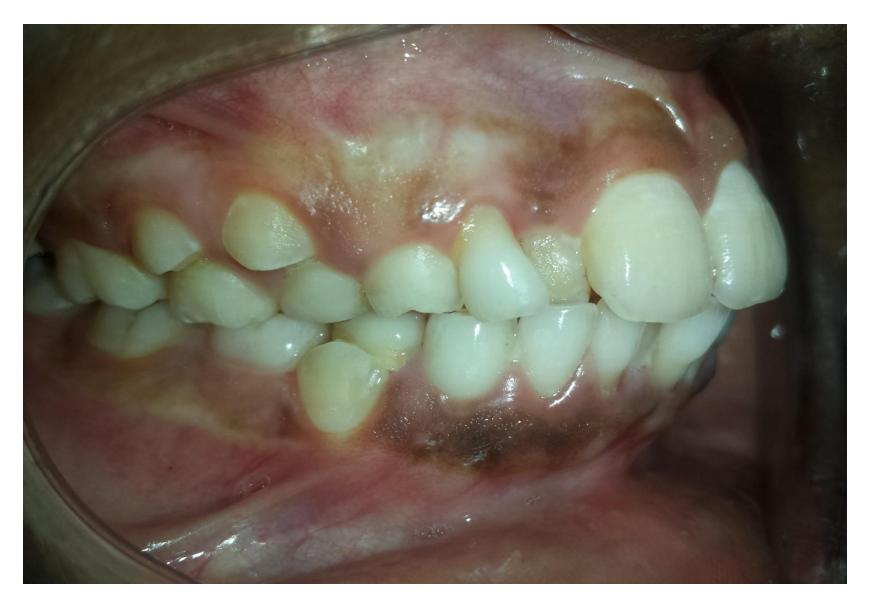

Left side view

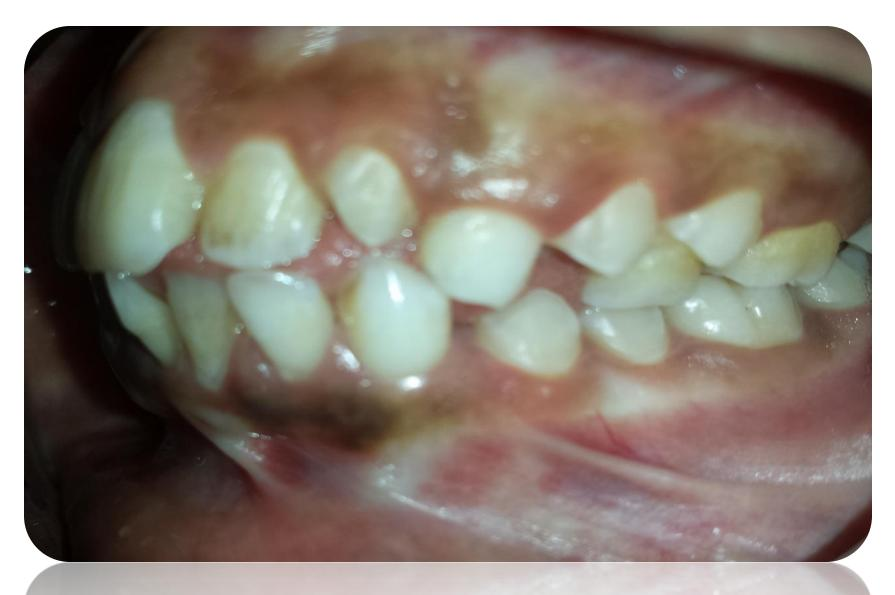

Upper teeth

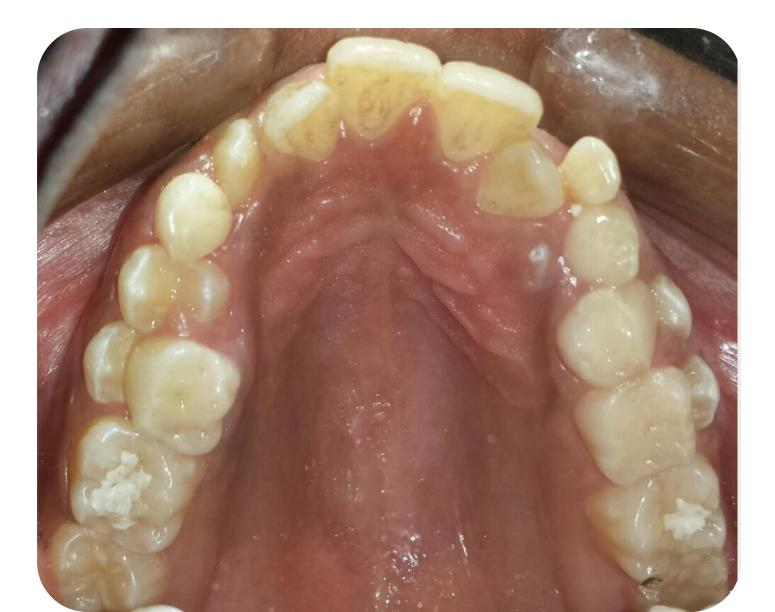

Lower teeth

