

Clinical Image

Title : Rheumatoid Arthritis

Reem Hamdy A Mohammed

Clinical Immunology and Rehabilitation, Faculty of Medicine, Cairo University, Egypt



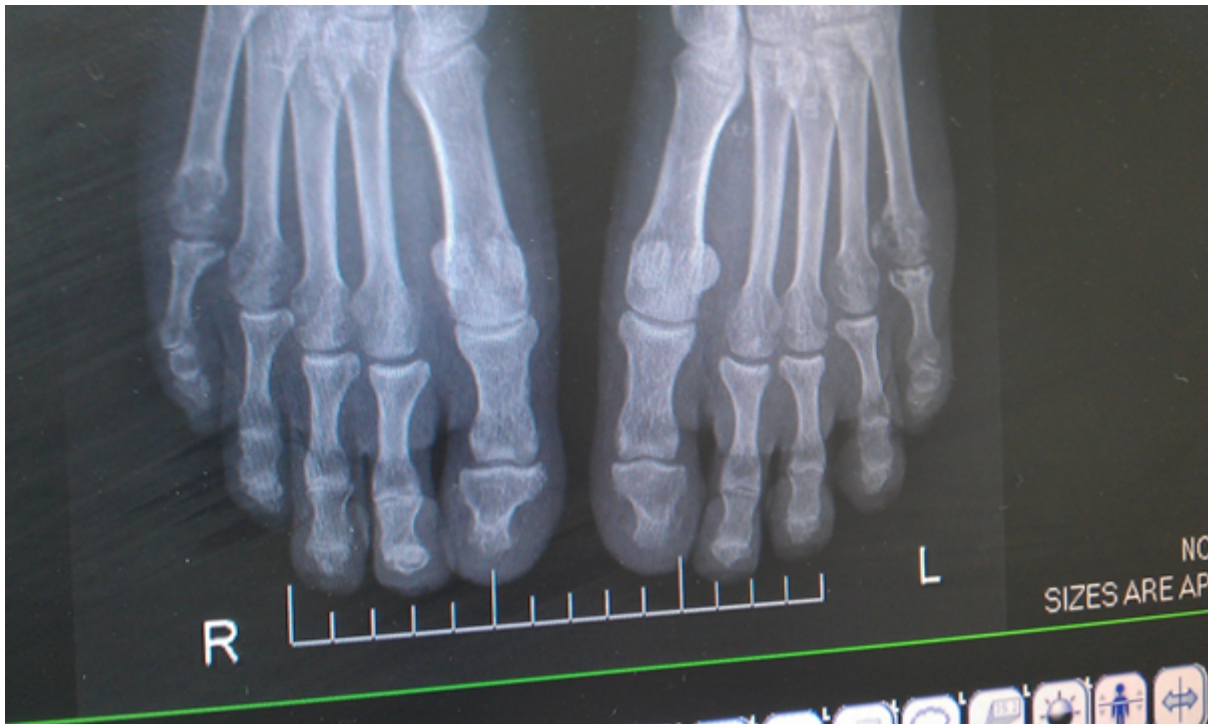

A 55 years old male with Rheumatoid arthritis of the feet affecting the 5th metatarsophalangeal joints both sides in a symmetrical pattern. The duration of the illness is 31/2 years, Rheumatoid factor was positive. The P-A plain radiographic film showing active erosions and cystic lesions affecting the head of the 5th metatarsal bone bilaterally and the corresponding phalanges in a symmetrical pattern.