

Clinical Image

Tongue Tie/Ankyloglossia

Amit Bhowmik*

Department of Emergency Medicine, Glocal Hospital, Krishnanagar, Nadia, West Bengal, India



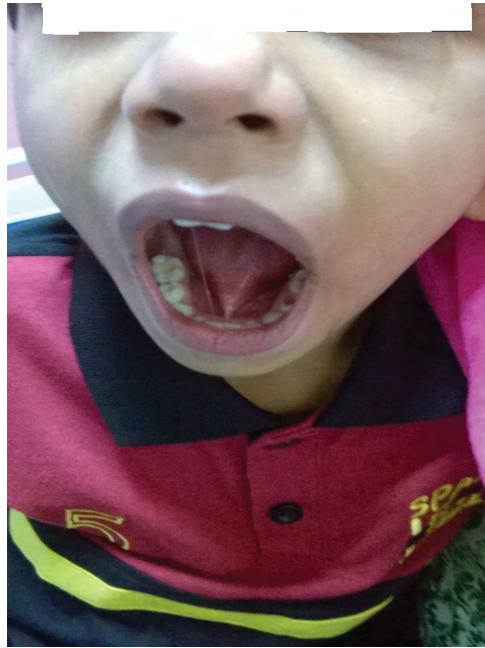

Figure: Tongue Tie/Ankyloglossia.

A 4 years old male child visited our Emergency Room (ER) with his parents with the tongue tie. He didn't complain of any significant physical disability except difficulty in pronouncing particular words. Mother said that breast feeding was painful. However now they want a surgery for the same. The child underwent tongue surgery and it has been cured which is shown in the Figure.

*Corresponding author: Amit Bhowmik, Department of Emergency Medicine, Glocal Hospital, Krishnanagar, Nadia, West Bengal, India, Tel: 91-33 4011 122; E-mail: amit007bhowmik@gmail.com

Citation: Bhowmik A (2016) Tongue Tie/Ankyloglossia. *Int J Clin Med Imaging* 3: 517. doi:[10.4172/2376-0249.1000517](https://doi.org/10.4172/2376-0249.1000517)

Copyright: © 2016 Bhowmik A. This is an open-access article distributed under the terms of the Creative Commons Attribution License, which permits unrestricted use, distribution, and reproduction in any medium, provided the original author and source are credited.
