

Clinical Image

## A Common Circulatory Condition: Peripheral Arterial Disease

Madeeha Subhan<sup>1\*</sup> and Waleed Sadiq<sup>2</sup>

<sup>1</sup>Capital Hospital Islamabad, Pakistan

<sup>2</sup>Department of Medicine, Shifa International Hospital, Pakistan



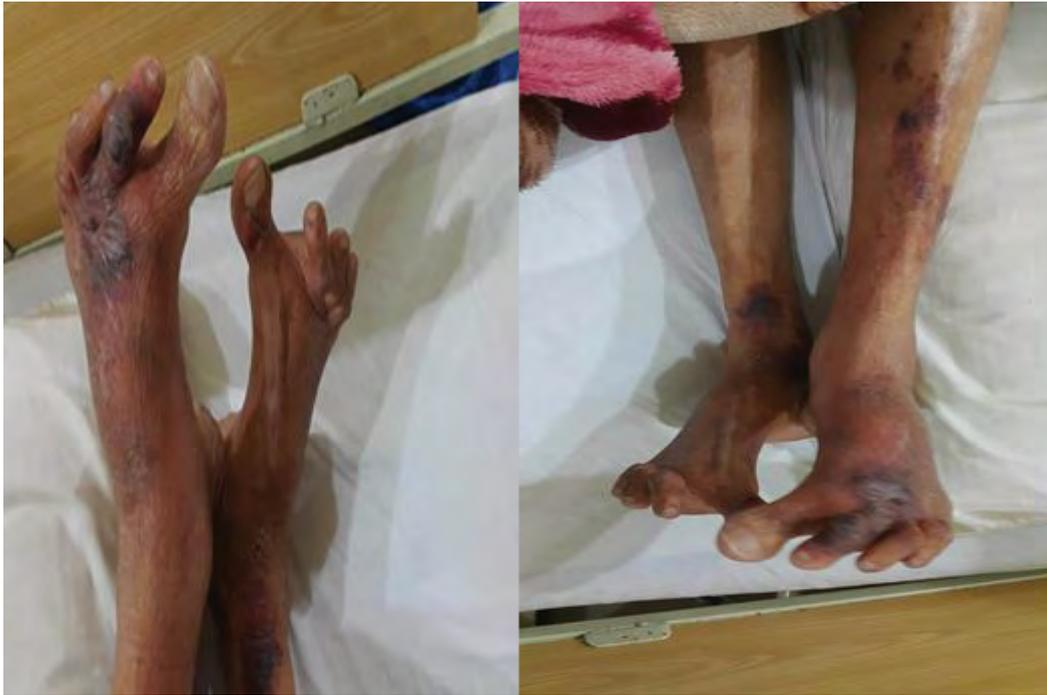

**Figure 1:** Ulcer and deformation of fingers due to peripheral arterial disease.

### Clinical Image

Peripheral artery disease (also called peripheral arterial disease) is a common circulatory problem in which narrowed arteries reduce blood flow to your limbs. A 59 year old female admitted with history of trauma to the right foot since two days (Figure 1). This resulted in ulcer and deformation of fingers.

---

\*Corresponding author: Madeeha Subhan, Capital Hospital Islamabad, Pakistan, Tel: +92-51-9221334-9; E-mail: [madeehas99@gmail.com](mailto:madeehas99@gmail.com)

Citation: Subhan M, Sadiq W (2017) A Common Circulatory Condition: Peripheral Arterial Disease. *Int J Clin Med Imaging* 4: 590. doi:[10.4172/2376-0249.1000590](https://doi.org/10.4172/2376-0249.1000590)

Copyright: © 2017 Subhan M, et al. This is an open-access article distributed under the terms of the Creative Commons Attribution License, which permits unrestricted use, distribution, and reproduction in any medium, provided the original author and source are credited.

---