

International Journal of Clinical & Medical Imaging

ISSN : 2376-0249 Vol 3 • Iss 8• 1000502 Aug, 2016 DOI: 10.4172/2376-0249.1000502

Clinical Image

Acute Ascending Aortic Dissection

Gaurav K Sharma*

Department of Internal Medicine, Mercy Hospital & Medical Center, Chicago, IL, United States

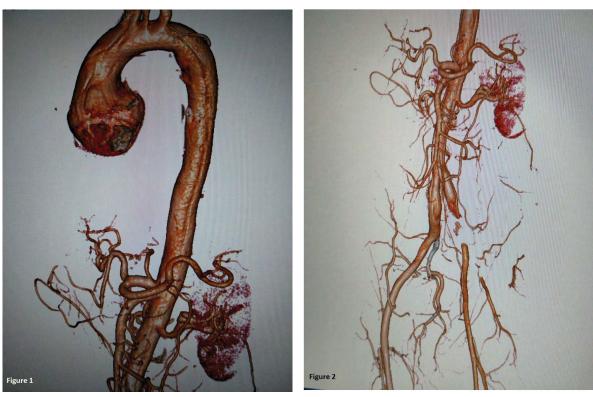

Figure 1: Acute ascending aortic dissection. Figure 2: Same patient with complete occlusion of left common illiac artery.

A 25 year old man presented to the hospital for severe abdominal pain right after weight lifting. Further imaging of the abdomen reveled that he had an acute dissection of the ascending aorta as well as a complete occlusion of the left common illiac artery as seen above (Figures 1 and 2).

Citation: Sharma GK (2016) Acute Ascending Aortic Dissection. Int J Clin Med Imaging 3: 502. doi:10.4172/2376-0249.1000502

Copyright: © 2016 Sharma GK. This is an open-access article distributed under the terms of the Creative Commons Attribution License, which permits unrestricted use, distribution, and reproduction in any medium, provided the original author and source are credited.

^{*}Corresponding author: Gaurav K Sharma, Department of Internal Medicine, Mercy Hospital & Medical Center, Chicago, IL-60616, United States, Tel: 630-287-0929; E-mail: gauravsk6@yahoo.com