



ISSN : IJCMI Volume 1 • Issue 3 • 1000156 March, 2014 http://dx.doi.org/10.4172/ijcmi.1000156

## **Clinical case blog**

## Title: Cardiovascular Magnetic Resonance (CMR) in Electrophysiology

## Emmanouil Petrou and Sophie Mavrogeni

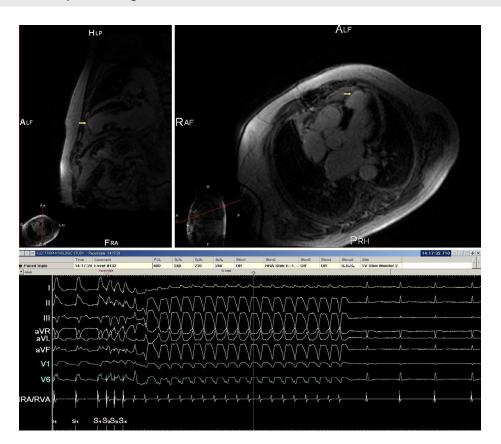

Cardiovascular Magnetic Resonance (CMR) images of an 83 year-old male patient with a history of ischemic cardiomyopathy and episodes of non-sustained ventricular tachycardia. Two and four chamber late gadolinium enhancement (LGE) visualization [1], demonstrating an aneurysmatic portion of the left ventricular apex with evident scar. During electrophysiology study, ventricular tachycardia was induced at the left ventricular outflow tract, thus confirming the CMR findings, and correlating myocardial scar tissue and ventricular arrhythmias [2].

## References

- 1. Mavrogeni S, Rademakers F, Cokkinos DV (2004) Clinical application of cardiovascular magnetic resonance. Hellenic J Cardiol 45:401-405.
- Mavrogeni S1, Petrou E, Kolovou G, Theodorakis G, Iliodromitis E (2013) Prediction of ventricular arrhythmias using cardiovascular magnetic resonance. Eur Heart J Cardiovasc Imaging 14: 518-525.

\*Corresponding author: Emmanouil Petrou and Sophie Mavrogeni, Onassis Cardiac Surgery Center, Athens, Greece, E-Mail: emmgpetrou@hotmail.com **Copyright:** © 2014 Petrou E. This is an open-access article distributed under the terms of the Creative Commons Attribution License, which permits unrestricted use, distribution, and reproduction in any medium, provided the original author and source are credited.