Clinical-Medical Image

Choroidal Melanoma: A Case Report

Abdelilah Drissi*, A Maniani, Habibchorfa Sara, Abir Lemrabet, R Saouab En-Naouali, El Fenni and Issam En-Nafaa

Department of Radiology, Mohammed V Military Hospital, Rabat, Morocco

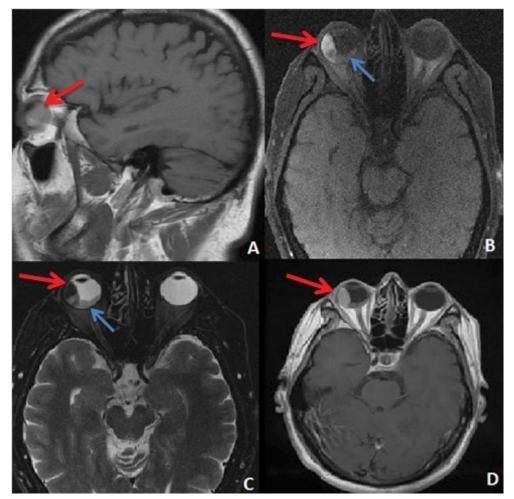

Figure 1: Orbito-cerebral MRI in sagittal section T1 (A), axial T1 Fat Sat (B), axial T2 (C) and axial T1 post-contrast (D): showing an intraocular mass of the left globe temporal quadrant hyperintense on T1 and T1 Fatsat, hypointense on T2, with an enhancement on post-contrast (Red Arrow) associated with a choroidal detachment (blue arrow).

Clinical-Medical Image

Our case is about a 40-year-old male who consults in an emergency for right monocular blindness. A cerebral CT was performed who shows a right intraocular mass spontaneously hyperdense. Besides, an orbital MRI with and without contrast was performed who objectified an intraocular choroid mass of the temporal left quadrant of the right eye. Who appears as high intense on T1-weighted (A) and T1 Fatsat (B), low intensity on T2-weighted image (C), with an enhancement on a post-contrast characteristic of a choroidal melanoma (D) associated with a choroidal detachment (Figure 1).

Received: 04 May 2022, Manuscript No. ijcmi-22-65950; **Editor assigned:** 06 May 2022, 2022, PreQC No. P-65950; **Reviewed:** 17 May 2022, QC No. Q-65950; **Revised:** 19 May 2022, Manuscript No. R-65950; **Published:** 27 May 2022, DOI: 10.4172/2376-0249.1000827

*Corresponding author: Abdelilah Drissi, Department of Radiology, Mohammed V Military Hospital, Rabat, Morocco, Tel: +212667759327; E-mail: khaoula. fifi@gmail.com; sarahabibchorfa36@gmail.com

Citation: Drissi A, Maniani A, Sara H, Lemrabet A, and En-Naouali RS, et al. (2022) Choroidal Melanoma: A Case Report. Int J Clin Med Imaging 9:827.

Copyright: © 2022 Drissi A, et al. This is an open-access article distributed under the terms of the Creative Commons Attribution License, which permits unrestricted use, distribution, and reproduction in any medium, provided the original author and source are credited.

Discussion

The Choroidal melanoma is a malignant tumor of the choroid and the most common primary intraocular tumor in adults. Its incidence is estimated at 6 cases per million per year with a predominance of the non-European white race. Clinically CM cause: vision loss, light flash. Ophthalmoscopic examination shows a pigmented mushroom-shaped mass, Fluorescein angiography objective a hyper fluorescent lesion, Doppler ultrasound shows a hyper vascularized echogenic mass. CT often identifies a hyperdense lesion with post-contrast enhancement, MRI is the most sensitive exam the tumour is characteristically hyperintense on T1 and hypointense on T2 due to the paramagnetic properties of melanin and exhibits a variable enhancement according to the degree of malignancy. Treatment includes radiotherapy, laser photocoagulation, local tumor resection, or even an enucleating [1-4].

Final diagnosis

Choroidal melanoma

Three differential diagnoses:

- Benign nevi
- Choroidal hemangiomas
- Choroidal metastases

Keywords: Choroidal melanoma; Malignant tumor; MRI

References

- [1] Singh P, Singh A (2012) Choroidal melanoma. Oman J Ophthalmol 5(1): 1-3.
- [2] Char DH, Stone RD, Irvine AR, Crawford JB, Hilton GF, et al. (1980) Diagnostic modalities in choroidal melanoma. Am J Ophthalmol 89:223-230.
- [3] El-Yamouni O, El-Khaoua M, Jebbar Z, Alami F, Mellal Z, et al. (2013) L'apport de l'IRM dans le mélanome choroïdien malin. Maroc Médical. 35:1-3.
- [4] Shields CL, Manalac J, Das C, Ferguson K, Shields JA (2014). Choroidal melanoma: Clinical features, classification, and top 10 pseudomelanomas. Cur Opin Ophthalmo 125:177-185.