

## Clinical case blog

## Title: Diatom test a Golden Standard test in Drowning Cases

## Vandana Vinayak<sup>1,2\*</sup>, T.D Dogra<sup>3,4</sup>, and Anupama Raina<sup>5</sup>

Senior Scientific Officer, Diatom Research Unit, State Forensic Science Laboratory, Haryana, India

<sup>2</sup>Department of Criminology and Forensic Science, Diatom Research Unit, Dr. H.S Gour Central University, Sagar, India

<sup>3</sup>Director and Head Forensic Medicine, All India Institute of Medical Sciences, New Delhi, India

<sup>4</sup>Vice Chancellor, Sri Guru Gobind Singh Tricentenary University, Gurgaon, India

<sup>5</sup>Senior Scientist, DNA division, Department of Forensic Medicine, All India Institute of Medical Sciences, New Delhi, India

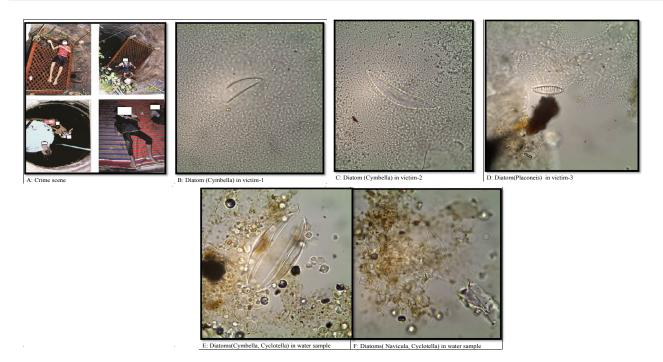

## **Case Report**

Diatom has yet again proved to be the only golden standard in death due to drowning cases. Diatom a silicaceous walled unicellular microorganism which like plants can photosynthesize is found in all the open water bodies which have all the essential micro and macro nutrients essential for their growth besides sun's energy. The reason why diatoms are difficult to be found in underground water pipes, closed water tanks, drinking water in our municipal water supplies and filtered water is that diatoms cannot survive without light. The typical feature of diatoms which makes it forensically important is that their hard silica wall which is acid resistant and when the biological sample favorably femur bone from the drowned victim is taken for diatom examination using concentrated nitric acid, all the planktons engulfed from water in drowning cases are destroyed except diatoms because of their wall made up of hard silica. In one of the cases in Maharashtra, India sudden death of three minor sisters with their bodies found in a well of a village (Panel A) created hue and cry in the whole nation suspecting it to be a case of rape and murder as opined by the doctors in a local government hospital, later when the DNA reports came negative on repetitive analysis performed by the state forensic laboratory of Maharashtra, it created a suspicion whether it was really a case of rape. The case was reexamined by head of forensic medicine AIIMS who opined that there was no visual sign of rape, the blood from the victims vagina and rectum was because the bodies were recovered 48 hours after death and by this time decomposition, putrefaction and bloating had already started, the medical doctors who earlier had given their opinion of rape and murder confessed that they are not forensic medicine doctors and were under legal pressure to perform autopsy immediately. The case was further referred to State Forensic Science Laboratory, Haryana, India for diatom test. The diatom test came positive for all the three minor victims and diatoms found were similar (Panel B, C, and D) to that found in the water sample (Panel E and F) collected from where the dead body was recovered.

\*Corresponding author: Vandana Vinayak, Department of Criminology and Forensic Science, Diatom Research Unit, Dr. H.S Gour Central University, Sagar, M.P, India. 470003. E-Mail: kapilvinayak@gmail.com.

**Copyright:** © 2014 Vinayak V. This is an open-access article distributed under the terms of the Creative Commons Attribution License, which permits unrestricted use, distribution, and reproduction in any medium, provided the original author and source are credited.