

International Journal of Clinical & Medical Imaging



Case Blog

Title: Erozive Pustular Dermatosis of Scalp: An Overlooked Entity

Arzu Kilic^{1*}, Hande Ersoz² and Zeliha Cetin³

¹Department of Dermatology, Balikesir University School of Medicine, Balikesir, Turkey

²Dermatology, Balikesir State Hospital, Turkey

³Pathology, Balikesir State Hospital, Turkey

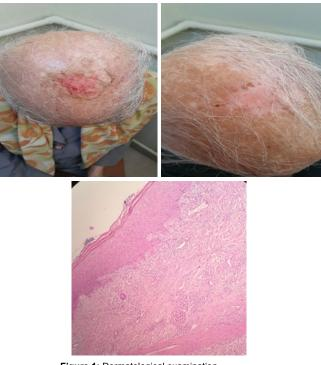

Figure 1: Dermatological examination. Figure 2: Results from punch biopsy. Figure 3: topical mometason furoate treatment.

Clinical Presentation

A 63-year-old female patient presented with erosion, crusting, and scabbing of the scalp for two months. She informed that she had had also alopecia for 10 years. She recalled a trauma on her scalp 15 days ago before the onset of erosions. Dermatological examination revealed the presence of extensive erosion, crusts in areas of scatricial alopecia, with tiny pustules on the sides of the erosion (Figure 1). Potassium hydroxide examination of pustule was negative. No microorganism was observed on bacterial and fungal cultures of pustules. A punch biopsy was performed from the skin lesion and on histopathological examination epidermal acanthosis, spongiosis, neutraophilic infiltration in stratum corneum and dense perivascular inflammatory infiltrates including neutrophil, lymphocyte and eosinophils were detected (Figure 2, HEx10). The clinical and histopathological findings led us a diagnosis of "erosive pustular dermatosis". The lesions healed completely with a 2-week topical mometason furoate treatment (Figure 3).

Erosive pustular dermatosis of the scalp is a rare condition characterized by sterile pustules, erosions, atrophy and crusted lesions on the scalp of skin . It usually develops in sun-damaged skin of elderly people with alopecia [1]. Although the etiology of the condition remains unidentified, it has been suggested to be triggered by local trauma such as incidental trauma, surgical

*Corresponding author: Kilic A, Department of Dermatology, Balikesir University School of Medicine, Balikesir, Turkey, Tel: +90-266-612 10 10/4430; Fax: +90-266-612; E-mail: kilicarzu@gmail.com **Copyright:** ©2015 Kilic et al. This is an open-access article distributed under the terms of the Creative Commons Attribution License, which permits unrestricted use, distribution, and reproduction in any medium, provided the original author and source are credited. procedures, skin graft, hair transplantation, physical or chemical procedures like topical retinoid, imiquimod, radiotherapy, cryotherapy, photodynamic therapy (PDT), or laser therapy. Erosive pustular dermatosis of the scalp can be misdiagnosed for other conditions like bacterial or fungal infections, inflammatory diseases such as IgA pemphigus, pustular psoriasis, cicatricial pemphigoid, actinic keratosis, or even squamous cell carcinoma [1,2].

Herein, a case of erosive pustular dermatosis with an onset after trauma is presented. We emphasize that clinicians should be aware of this entity not to misdiagnosis as other inflammatory and neoplastic entities.

References

- 1. Caputo R, Veraldi S (1993) Erosive pustular dermatosis of the scalp. J Am Acad Dermatol 28: 96-98.
- 2. Tardio NB, Daly TJ (2011) Erosive pustular dermatosis and associated alopecia successfully treated with topical tacrolimus. J Am Acad Dermatol 65: e93-4.