ISSN: 2376-0249

Vol 6 • Iss 5 • 1000651 May, 2019

Clinica-Medical Image

Ga-68 PSMA-11 PET in Progressive Prostate Cancer

Dagar H* and Norouzbeigi H

Cancer Research Center, Razavi Hospital, Emam Reza International University, Mashhad, Iran

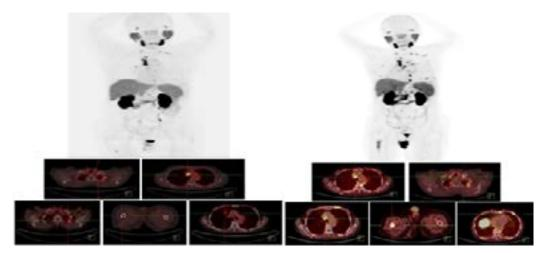

Figure 1: Early Ga68-PSMA-11 PET/CT with 11 ng/ml PSA level. MIP section and trans-axial metastasis involvement lesions.

Figure 2: Following Ga68-PSMA-11 PET/CT with 36 ng/ml PSA level. MIP section and transaxial metastasis involvement lesions.

Keywords:

Ga-68 prostate specific membrane antigen; Positron emission tomography/Computed tomography; Prostate carcinoma

Clinical Image

A 74 years old male patient underwent Ga-68 PSMA-HBED-CC PET/CT for restaging of prostate carcinoma. He had diagnosed as prostate adenocarcinoma in 2016 and been followed up in 2017 using Ga-68 PSMA-11. Additionally chemoradiation therapy using taxotere following partial cystectomy had been applied for high grade invasive prostate carcinoma. After chemotherapy and hormone therapy (Zometa), patient underwent Ga-68 PSMA PET/CT for elevation of serum prostate specific antigen levels (early scan). In the early PET/CT scan patient had PSA=11 ng/ml. For this procedure 60 MBq of Ga-68 PSMA-11 was administered intravenously via the left antecubital vein. To allow for distribution and uptake of radiotracer, the patient was allowed to rest quietly for 60 min in a shielded room. Imaging was performed on an integrated 6-slice PET/CT scanner, with scanning from the skull base to the toes. CT scanning was performed without oral or intravenous contrast material. In maximum intensity projection and trans-axial fused images, multiple medistinal lymph node involvement in supraclavicular, restrosternal, lower paratracheal and left internal mammary stations high uptake were detected (Figure 1). In addition, lymph node involvement in the para-aortic area (3-4 small sizes lymph nodes), right iliac wing and T9 and 11th left ribs were reported.

After following the patient who underwent hormone therapy each three months, PSA level rose up from 11 to 36 ng/ml and chemotherapy with no change in PSA levels was regarded. Therefore, Ga-68 PSMA PET/CT has been performed again for imaging of recurrent prostate carcinoma progression. After interpretation of these results, we found same scan patterns like pervious study in the bilateral supaclavicular lymph nodes, 9 mm lymph node in the paratracheal region, 15 mm lymph node in the retrosternal area. Furthermore, 2-3 another lymph nodes in the lower paratracheal and retrosternal stations with increased uptake were noted. Lymph node in AP window which was 8 mm with SUV max=10 now became 20 mm with SUV max=17.3. Finally, new lymphatic involvements in the left retrocrural, AP window in addition to the previously

Citation: Dagar H, Norouzbeigi H (2019) Ga-68 PSMA-11 PET in Progressive Prostate Cancer. Int J Clin Med Imaging 6: 651.

Copyright: © 2019 Dagar H , et al. This is an open-access article distributed under the terms of the Creative Commons Attribution License, which permits unrestricted use, distribution, and reproduction in any medium, provided the original author and source are credited.

^{*}Corresponding author: Dagar H, Cancer Research Center, Razavi Hospital, Emam Reza International University, Mashhad, Iran, Tel No: 0098938489851; E-mail: reza.lt.dadgar@gmail.com

noted multiple medistinal lymph node involvement in supraclavicular, retrosternal, lower paratracheal and left internal mammary stations were diagnosed. Moreover, lymph node involvement in the para-aortic area (3-4 small sized lymph nodes) and new bone lesions in the sternum, left scapula, multiple ribs, T5, multiple lower thoracic and lumbar vertebrae and iliac wings were seen (Figure 2).