

## **Clinical-Medical Image**

## Hepatic Steatosis: Non-Enhanced CT

Belkouchi Lina, Bourekba Iliass, Outznit Mustapha, Nazik Allali, Latifa Chat, El-Haddad Siham

Department of Radiology, Children Hospital of Rabat, Ibn Sina University Hospital, Faculty of Medicine and Pharmacy of Rabat, Morocco

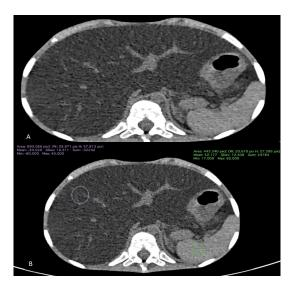

**Figure 1:** Abdominal non enhanced CT scan showing reduced attenuation of liver parenchyma compared to the spleen (A), with a liver attenuation value of -34HU and a spleen attenuation of 52HU (B), in favour of hepatic steatosis.

## **Clinical Image**

Hepatic steatosis is the presence of fat vacuoles in hepatocytes. Liver biopsy was used to confirm diagnosis, however being invasive with complication risks, imaging have become a non-invasive method of choice to confirm diagnosis and even quantify hepatic steatosis, allowing the evaluation of the liver parenchyma in a wider range. Imaging modalities include ultrasonography (US), CT-scan and MRI. US may lead to diagnosis if over 20% of liver parenchyma contains fat vacuoles. This will be revealed through the presence of hepatomegaly associated to an increased echogenicity of the liver compared to the renal cortex. MRI is considered as the examination of choice to diagnose and quantify liver fat; however, it is not always available. CT-scan is an alternative imaging method, being more accessible with fast acquisitions. It has been considered as a non-invasive reference method, along with the MRI, in the diagnosis of hepatic steatosis.

The accumulation of intra cellular fat is revealed in unenhanced CT as a reduced attenuation of liver parenchyma compared to the spleen. Liver parenchyma attenuation value normally exceeds the spleen's by 8-10 HU, in unenhanced CT. Measurement is done by manually placing a ROI (Region Of Interest) in the right hepatic parenchyma and the spleen parenchyma (Figures 1A and 1B); A ratio <1.1 is an indicator of hepatic steatosis. If liver attenuation is <1HU, it may indicate the presence of >30% of liver parenchyma fat. Enhanced CT scan has proven its efficiency in quantifying hepatic steatosis between mild moderate or severe, and is based on liver contrast attenuation, with or without considering splenic attenuation. In contrasted CT at a portal phase between 80-100s the presence of a difference of attenuation between liver parenchyma and the spleen> 20HU is almost specific of hepatic steatosis. CT-scan is nowadays a reference standard to detect moderate to advanced liver steatosis.

Keywords: Liver; Steatosis; Imaging; CT

## **Declaration of Interests**

The authors declare that they have no competing interests.

\*Corresponding author: Belkouchi Lina, Department of Radiology, Children Hospital of Rabat, Ibn Sina University Hospital, Faculty of Medicine and Pharmacy of Rabat, Morocco, Tel: +00212659142787; E-mail: belkouchilina@gmail.com

Citation: Lina B, Iliass B, Mustapha O, Allali N, Chat L, et al. (2021) Hepatic Steatosis: Non-Enhanced CT. Int J Clin Med Imaging 8:770.

**Copyright:** © 2021 Lina B, et al. This is an open-access article distributed under the terms of the Creative Commons Attribution License, which permits unrestricted use, distribution, and reproduction in any medium, provided the original author and source are credited.