ISSN: 2376-0249

Vol 6 • Iss 5 • 1000652 May, 2019

Clinica-Medical Image

Importance of Photographic Evaluation in Oblique Muscle Surgery

Shrey Gupta* and Smita Grover

Department of Pediatrics Opthalmology, Vision Eye Centre, New Delhi, India

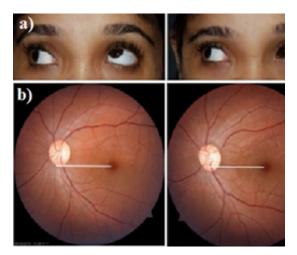

Figure 1: a) Pre-operative clinical picture with corresponding fundus photo showing extorsion as evident by the relative position of disc with center of fovea; b) Post-operative clinical picture with corresponding fundus photo showing correction of extorsion as evident by normal relative position of disc with centre of fovea.

Keywords

Photographic evaluation; Squint; Oblique muscle surgery

Clinical Image

Ocular torsion is measured by various techniques like slit lamp biomicroscopy, indirect ophthalmoscopy, fundus photography and infrared imaging. On fundus photography, the torsional position of the eye is considered normal if a horizontal line drawn through the center of fovea passes within the inferior third of the disc. Fundus extorsion occurs in V pattern strabismus, dissociated vertical deviation, superior oblique palsy and primary inferior oblique over action. If inferior oblique muscle over action causes extorsion, recession is performed. Documenting preoperative torsion by fundus photography aids in analyzing the postoperative alignment and helps in explaining the results of surgery to the patient (Figure 1).

Citation: Gupta S, Grover S (2019) Importance of Photographic Evaluation in Oblique Muscle Surgery. Int J Clin Med Imaging 6: 652.

Copyright: © 2019 Gupta S, et al. This is an open-access article distributed under the terms of the Creative Commons Attribution License, which permits unrestricted use, distribution, and reproduction in any medium, provided the original author and source are credited.

^{*}Corresponding author: Shrey Gupta, Department of Pediatrics Opthalmology, Vision Eye Centre, 19-Siri Fort Road, New Delhi, India, E-mail: shre2809@gmail.com