ISSN: 2376-0249

Vol 4 • Iss 12• 1000592 Dec, 2017

DOI: 10.4172/2376-0249.1000592

## **Clinical Image**

## Large Arachnoid Cist with Daily Headache

Necati Uzun<sup>1\*</sup> and Ahmet Burak Elbeyli<sup>2</sup>

<sup>1</sup>Consultant Child and Adolescent Psychiatrist, Elazığ Psychiatry Hospital, Elazığ, Turkey <sup>2</sup>Department of Neurology, Meram School of Medicine, Necmettin, Erbakan University, Konya, Turkey

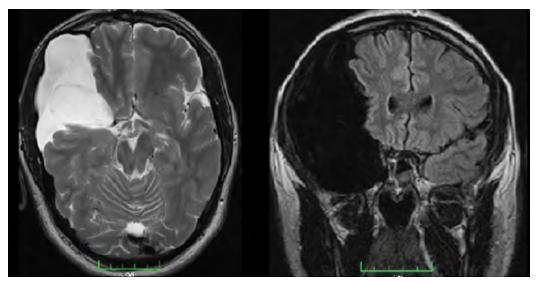

Figure 1: MRI of the brain showing arachnoid cyst.

## **Clinical Image**

The case presented here was a 25-year-old man consulted our hospital with a tension-type headache. He had been having this problem for about one year. Also, he had been diagnosed with attention deficit hyperactivity disorder in childhood, and he was using methylphenidate - immediate release (MPH-IR) daily regularly. Firstly, we stopped the methylphenidate-IR for one month because of its side effects. However, his tension-type headache continued. Secondly, we referred the patient to MRI scanning. MRI of the brain revealed an arachnoid cyst, measuring 10.4 cm by 9.2 cm by 6.3 cm, with massive pressure effect on the right cerebral hemisphere (Figure 1). Lastly, etodolac has been prescribed to prevent headaches. One month later patients had no troubles with headaches. In summary, large arachnoid cist might be a cause of ADHD in childhood because of its mass effect on prefrontal cortex and can cause tension-type headaches with any other neurological complication.

Citation: Uzun N, Elbeyli AB (2017) Large Arachnoid Cist with Daily Headache. Int J Clin Med Imaging 4: 592. doi:10.4172/2376-0249.1000592

Copyright: © 2017 Uzun N, et al. This is an open-access article distributed under the terms of the Creative Commons Attribution License, which permits unrestricted use, distribution, and reproduction in any medium, provided the original author and source are credited.

<sup>\*</sup>Corresponding author: Necati Uzun, Consultant Child and Adolescent Psychiatrist, Elazığ Psychiatry Hospital, Elazığ, Turkey, Tel: +905057347208; E-mail: necatiuzun@gmail.com