ISSN: 2376-0249

Vol 3 • Iss 10 • 1000512 Oct, 2016

DOI: 10.4172/2376-0249.1000512

Case Blog

Nocardia Brain Abscess in a Patient of Lung Cancer

Hsiang Kao¹, Che-An Tsai², Ming-Hsi Sun³, Jin-An Huang³, Chi-Cheng Chang⁴ and Sung-Yuan Hu^{1,5,6}*

¹Department of Emergency Medicine, Taichung Veterans General Hospital, Taiwan

²Division of Infection, Taichung Veterans General Hospital, Taiwan

³Center of Neurology, Taichung Veterans General Hospital, Taiwan

⁴Division of Chest, Taichung Veterans General Hospital, Taiwan

⁵School of Medicine, Taichung Veterans General Hospital, Taiwan

⁶Institute of Medicine, Chung Shan Medical University, Taichung Veterans General Hospital, Taiwan

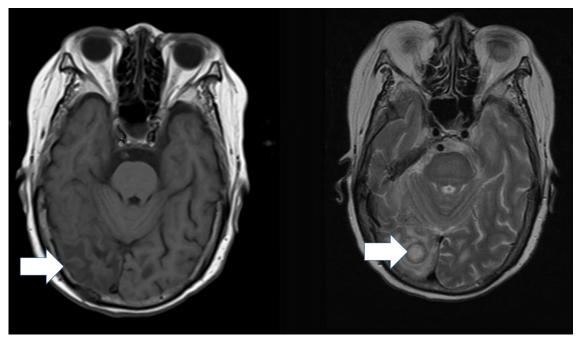

Figure 1: Magnetic resonance imaging of the brain demonstrated a new focal lesion over the occipital lobe with edema consistent with brain abscess. Nocardia was found by Gram stain of biopsy tissue.

Abstract

Nocardia infection is reported to increase in numbers due to the increment of immunocompromised patients. The insidious onset of Nocardia infection and the complexity of clinical presentation in Central Nervous System (CNS) often will be a challenge to the clinicians. The traditional drug of choice for the Nocardia infection is sulfamethoxazole/trimethoprim. However, as the resistance to the drug increases, other antibiotics should be considered to render alternatives. Linezolid could be the one of the options. We report a case of brain abscess of *Nocardia asteroids* in a 71-year-old woman of lung cancer.

Keywords: Brain abscess; Lung cancer; Nocardia infection

Clinical Presentation

A 71-year-old woman of lung cancer, adenocarcinoma, left lower lobe, T3NxM1b, with lung to lung, liver, and brain metastasis had began to receive oral target therapy with Irresa and the whole brain radiotherapy (WBRT) was recommended. Chest X-ray

Citation: Kao H, Tsai CA, Sun MH, Huang JA, Chang CC, et al. (2016) Nocardia Brain Abscess in a Patient of Lung Cancer. Int J Clin Med Imaging 3: 512. doi:10.4172/2376-0249.1000512

Copyright: © 2016 Kao H et al. This is an open-access article distributed under the terms of the Creative Commons Attribution License, which permits unrestricted use, distribution, and reproduction in any medium, provided the original author and source are credited.

^{*}Corresponding author: Sung-Yuan Hu, 1650 Taiwan Boulevard Sect. 4, Taichung 40705, Taiwan, Tel: 04-2359-2525, Fax: 04-2359-4065; E-mail: song9168@pie.com.tw

revealed shrinkage of the tumor dramatically after Irresa. Agitation and inappropriate behavior seized her, which had been attributed to brain metastasis and complication of WBRT. However, vague opacity of both lung fields increased and antibiotics had been used, but her condition deteriorated to respiratory failure. Endotracheal intubation and mechanical ventilation were used, and then she was transferred to respiratory intensive care unit.

Magnetic resonance imaging of brain showed one brain abscess with diameter of 11 mm over the right occipital area (Figure 1). Careful neurologic examination was done, but it revealed neither defect of visual fields nor deficit of motor function. Empirical antibiotics were given for 2 weeks. Computed tomography of brain revealed the increasing abscess in diameter to 16 mm. Biological examination of the sampled fluid through the craniotomy revealed *Nocardia asteroids*. Intravenous (IV) sulfamethoxazole/trimethoprim was given, but low grade fever persisted. Meanwhile, IV linezolid was introduced to cover Nocardia infection of the brain for 3 weeks and she became clear gradually. Oral linezolid was used for 10 weeks.

Nocardia is the soil-borne aerobic bacteria of the order actinomycetales, a gram-positive numerous non-motile filaments and partially acid-fast, mainly occurring in the lungs, brain or skin. It is an opportunistic pathogen usually through inhalation or direct cutaneous inoculation, so primary infection is pulmonary or cutaneous and brain abscess is the characteristic lesion of CNS infection through hematogenous spread [1]. The incidence of Nocardia brain abscess is only 2%. The mortality of Nocardia brain abscess is 20-55% in immunocompromised and immunocompetent patients, respectively [2]. It is difficulty and delayed in diagnosis and management because of paucity of clinical and laboratory signs of infection and insidious manifestations [3]. Nocardiosis is increasingly being diagnosed in the recent years due to increasing number of immunocompromised hosts and improvement of modality in the detection of *Nocardia* species in clinical laboratories. The first-line therapy of Nocardia infection is sulphonamides/trimethoprim and linezolid is an alternative drug if allergy or resistance [4].

References

- 1. Tan CK, Lai CC, Lin SH, Liao CH, Chou CH, et al. (2010) Clinical and microbiological characteristics of nocardiosis including those caused by emerging Nocardia species in Taiwan, 1998-2008. Clin Microbiol Infect 16: 966-972.
- 2. Uneda A, Suzuki K, Okubo S, Hirashita K, Yunoki M, et al. (2016) Brain abscess caused by Nocardia asiatica. Surg Neurol Int 7: 74.
- 3. Schiaroli E, Pasticci MB, De Carolis E, Mello E, Pallotto C, et al. (2016) Diagnosis of Nocardia paucivorans central nervous system infection by DNA sequencing from paraffin-embedded tissue. Infez Med 24: 147-152.
- 4. Kim YK, Sung H, Jung J, Yu SN, Lee JY, et al. (2016) Impact of immune status on the clinical characteristics and treatment outcomes of nocardiosis. Diagn Microbiol Infect Dis 85: 482-487.