

International Journal of Clinical & Medical Imaging



ISSN : IJCMI Volume 1 • Issue 6 • 1000223 June, 2014 http://dx.doi.org/10.4172/ijcmi.1000223

Clinical Image

Title: Superior Cerebellar Artery Compressing the Trigeminal Nerve

Prashanth Panta*, and Venkat Raghavender Reddy

Department of Oral Medicine and Radiology, MNR Dental College and Hospital, India

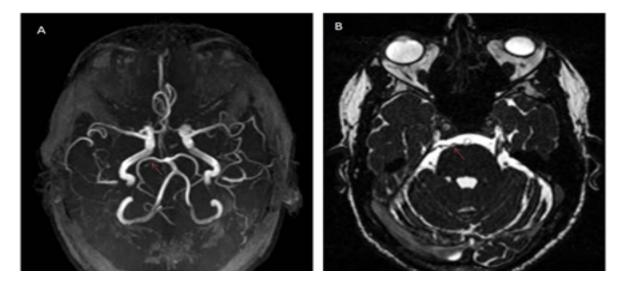

This is a 53 year old Caucasian man, with past medical history of tobacco use, COPD, referred to our hematology clinic due to hyper dense liver on CT scan that was done for work up of weight loss and also high ferritin. He had complaints of mild fatigue and joint pain mostly at 2nd and 3rd MCP going.

*Corresponding author: Prashanth Pant, Department of oral medicine and radiology, MNR Dental College and Hospital, Narsapurroad, Sangareddy (502294), Andhra Pradesh, India, Tel: 91-9701806830; <u>E-Mail: maithreya.prashanth@gmail.com</u>

Copyright: © 2014 Nair BS. This is an open-access article distributed under the terms of the Creative Commons Attribution License, which permits unrestricted use, distribution, and reproduction in any medium, provided the original author and source are credited.