ISSN: 2376-0249

Vol 6 • Iss 8 • 1000659 July, 2019

Clinica-Medical Image

Supernumerary Breast in an Adolescent girl

Maha Oudrhiri*, Houda Oubejja, Fouad Ettayebi, Hicham Zerhouni

Department of Pediatric Surgical Emergencies, Faculty of Medicine and Pharmacy, Rabat Children's Hospital, Mohamed V University, Rabat, Morocco

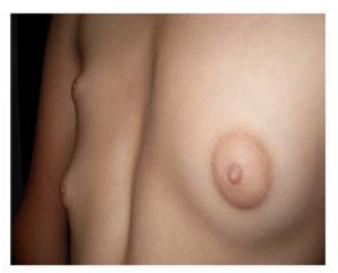

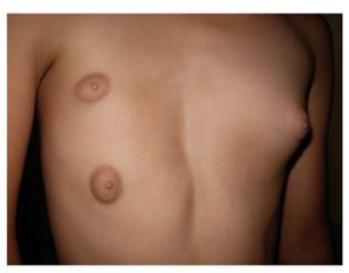

Face view

Profile view

Figure 1: Unilateral supernumerary breast (a) Face view and (b) Profile view.

Introduction

A 14-year-old girl presented to the surgical consultation room with brown skin lesion over the right scapula which enlarged in size and became deeper in color over the last year. There were no symptoms associated with this lesion and No similar case in the family. On examination, she was asthenic girl in the III stage of puberty (Tanner classification). Under the right breast, she had a nipple and areola with a small part of glandular tissue. A plastic surgery was proposed to the patient. The mother being not consenting, she refused the surgery (Figure 1).

Keywords: Adolescent girl; Puberty; Areola

Citation: Oudrhiri M, Oubejja H, Ettayebi F, Zerhouni H (2019) Supernumerary Breast in an Adolescent girl. Int J Clin Med Imaging 6: 663.

Copyright: © 2019 Oudrhiri M, et al. This is an open-access article distributed under the terms of the Creative Commons Attribution License, which permits unrestricted use, distribution, and reproduction in any medium, provided the original author and source are credited.

^{*}Corresponding author: Maha Oudrhiri, Department of Pediatric Surgical Emergencies, Faculty of Medicine and Pharmacy, Rabat Children's Hospital, Mohamed V University, Rabat, Morocco, E-mail: oudrhiri.md.phd@gmail.com