ISSN: 2376-0249

Vol 8 • Iss 5 • 1000756 May, 2021

Clinical-Medical Image

Unruptured Delivery of Posterior Fossa Hydatid Cyst in Child

Armel Junior Tokpo, Baderddine Mohammadine, Kaoutar Stitou, Fayçal Lakhdar, Mohammed Benzagmout, Khalid Chakour, Mohammed El-Faiz Chaoui

Teaching Hospital of Fes, Morocco

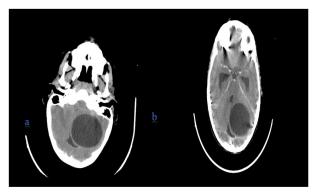

Figure 1: Brain CT scans (a: Before and b: After contrast administration) showing a well delineated hypodense unenhancing mass compressing the fourth ventricule without peripheral edema but with obstructive hydrocephalus.

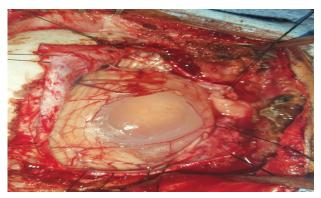

Figure 2: Intra operative view of the cyst disrupting cortical cerebellar cortex and stretching superficial vessels.



Figure 3: Complete cyst removal.

Clinical Image

We report the case of a 5-years-old boy, presenting progressive headaches and mild cerebellar syndrome (gait disturbance, dysmetria) without significant burden on life's quality. Funduscopic examination revealed grade 2 papilledema. Brain CT scan disclosed a left cerebellar hypodense unenhanced formation compatible with hydatid cyst (Figure 1). No others location had been found on chest, abdominal and pelvic computed tomography scan. During surgery, the cyst came to view after sub occipital craniotomy and dura opening (Figure 2) disrupting the cortical surface of the left cerebellum hemisphere. Complete delivering is achieved without rupture (Figure 3).

Hydatid disease is a worldwide disease caused by *Echinococcus* tapeworm. Two species (*Echinococcus granulosis* and *Echinococcus multilocularis*) are linked with humans [1]. Among possible locations, intracranial hydatid cysts are rare (1% to 2%) and posterior fossa's ones are exceptional [1,2]. This affection is an endemic disease in Morocco and children between 5-8 years old are much more concerned [2].

Multiple symptoms related to posterior fossa hydatid cyst could be encountered. Cerebellar syndrome, delayed intracranial hypertension signs (headaches, vomiting, seizures...), cranial nerve deficits [2] or long pathways signs. Brain CT scan is a gold standard for approaching the diagnosis. Typically (as in this case) it is hypodense well limited intra parenchymatous formation without peripheral edema and enhancement after gadolinium injection [2].

Citation: Tokpo AJ, Mohammadine B, Stitou K, Lakhdar F, Benzagmout M, et al. (2021) Unruptured Delivery of Posterior Fossa Hydatid Cyst in Child. Int J Clin Med Imaging 8:756.

Copyright: © 2021 Tokpo AJ, et al. This is an open-access article distributed under the terms of the Creative Commons Attribution License, which permits unrestricted use, distribution, and reproduction in any medium, provided the original author and source are credited.

^{*}Corresponding author: Tokpo AJ, Teaching Hospital of Fes, Morocco, Tel: 00212658372389; E-mail: armeljuniort@yahoo.com

Surgical evacuation of the cyst is mandatory and includes different options (hydraulic dissection of Arana Iniguez, ponction-aspiration of the cyst). In this case the patient was secured to the operating table. Gradual table tilting associated with hydraulic dissection and gentle manual pression to roll the cyst out of the cerebellum have been conducted with success. Post operatively the boy was doing well and medical treatment with Albendazole has been conducted.

Keywords: Posterior fossa; Hydatid cyst; Child

Declaration of Interests

The authors declare that they have no competing interests.

References

- 1. Humam T, Singh H, Raswan US, Bhat AR, Kirmani AR, et al. (2018) Pediatric intracranial hydatid cyst: A case series with literature review. Pediatr Neurosurg. 53(5): 299-304.
- 2. Saqui AE, Aggouri M, Benzagmout M, Chakour K, Faizchaoui ME (2017) Hydatid cyst of the posterior fossa. Pan Afr Med J. 26:133-133.