

## Clinical Image

### Title: A Rare Report of Verrucose Carcinoma of Right Leg - A Clinical Image

Pouria Adeli Rankohi<sup>1</sup>, Yahya Jand<sup>2</sup> and Reza Bidaki<sup>3\*</sup>

<sup>1</sup>Department of Radio Oncotherapy, Ramezan Zade Radio therapy center, Shahid Sadoughi of Yazd university of medical sciences, Yazd, Iran

<sup>2</sup>Golestan University of Medical Sciences, Gorgan, Shahid Sadoughi of Yazd University of medical sciences, Yazd, Iran

<sup>3</sup>Research center of Addiction and Behavioral sciences, Shahid Sadoughi of Yazd University of medical sciences, Yazd, Iran



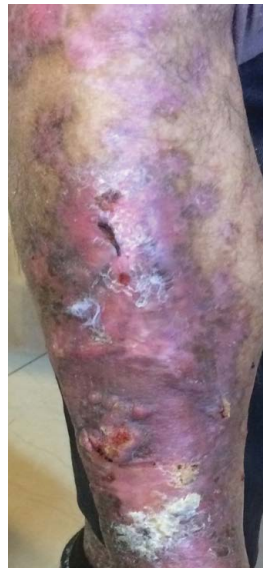

Figure 1: Macroscopic view of verrucose carcinoma

**Keywords:** Verrucose carcinoma; Leg; Eruptive lesion

The patient is a 70 year-old-man. He is a farmer; he had multiple eruptive lesions in right leg from late childhood. The similar lesion has been seen in his maternal family. These lesions have been spread and growth and from six months ago. He had no history of cigarette smoking, alcohol consumption and substance use.

#### Clinical Data

Vast congenital lesions on the shin, suspected of malignancy such as Kaposi sarcoma and others.

#### The Macroscopic Description

A single piece of gray-white, skin-covered, soft, solid tissue, measuring

#### The Pathology Report after Excision and Biopsy

#### The microscopic description

The specimen shows part of skin with severe hyperkeratosis. Papillomatosis, acanthotic epidermis, some squamous horn cysts and pseudo-horn cysts, and lymphocytic infiltration in upper dermis.

The pathologist reported that she hasn't found margin of free of tumor.