

International Journal of Clinical & Medical Imaging



Case Blog

Title: An Asymptomatic Femoroacetabular Impingement: Incidental Finding after Car Crash

Carlos A. Gonzalez-Gomez¹, Juan F. Camacho-Ruiz¹ and Juan S. Barajas-Gamboa^{1,2,*}

¹Programa de Medicina, Facultad de Ciencias de la Salud, Universidad Autónoma de Bucaramanga (UNAB), Bucaramanga, Colombia, USA ²Department of Surgery, University of California San Diego, San Diego, USA

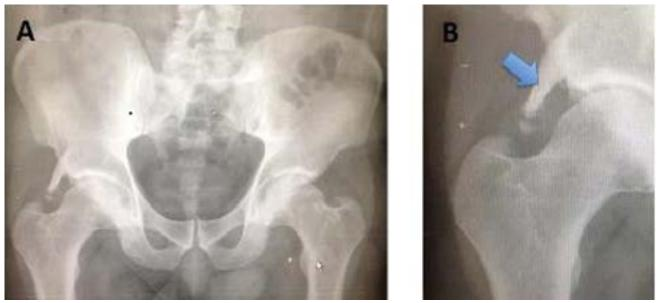

Figure 1: A) Pelvis, hip joint and femur X-rays. B) Blue arrow shows femoro-acetabular lesion.

Introduction

A 37 year-old male was incidentally diagnosed to have an acetabular osteophyte on X rays performed at the Emergency Room, while a hip injury was ruling out after a car accident. The radiological findings and differential diagnosed are briefly discussed. An informed consent was signed by the patient for publication and academic purposes.

Keywords: Acetabular osteophyte; Ostheoartrosis; Hip; Femoro-acetabular impingement

Clinical Scenario/Question

A previously healthy, 37 year-old male was brought to the emergency room after a car accident, apparently with hip joint injury. The patient referred pain in both hips and mild functional limitation to walk.

What is the possible diagnosis?

- 1. Hip ostheoartrosis
- 2. Femoro-acetabular impingement
- 3. Ostheoartritis
- 4. Fracture of the hip
- 5. Hip dysplasia

*Corresponding author: Barajas-Gamboa JS, Department of Surgery, University of California at San Diego, 9500 Gilman Drive La Jolla, San Diego, CA, 92093, USA, Tel: 1 858-246-1004; E-mail: jbarajasgamboa@gmail.com

Copyright: © 2015 Gonzalez-Gomez, et al. This is an open-access article distributed under the terms of the Creative Commons Attribution License, which permits unrestricted use, distribution, and reproduction in any medium, provided the original author and source are credited.

• Page 2 of 2 •

Figure 1 shows an acetabular osteophyte. These findings suggest a hip Femoro-acetabular impingement. No similar lesions were present in the contralateral hip. The patient was counseled and reassured about the radiological findings. Pain and non-steroidal anti-inflammatory medications were prescribed for one week and the patient was recommended to rest the affected joint. Furthermore, a follow-up visit with orthopedic surgery specialist in one month was requested.

Femoro-acetabular impingement is an anatomical disturbance of the hip, caused by a deformity of the acetabulum, femur or both, that causes an abnormal contact between both structures during certain movements. Its prevalence is from 10 to 15% and causes chronic inguinal pain [1]. It can be confused with several other causes of inguinal pain such as hernias, facet syndromes, a renal colic, etc. [2].

Patients with this condition are usually young, White, with a normal Body Mass Index (BMI), and more frequently female than male patients [3], with inguinal pain that may appear after a minor trauma. During physical examination, pain may be elicited by internal rotation and abduction movements of hip, flexed in 90°. Plain hip X ray is the most commonly used diagnostic method. Non-steroidal anti-inflammatory drugs and physical therapy can be used to improve pain, but the definitive treatment is surgical (open and arthroscopic surgery) [4]. As seen in Figure 1, there is an acetabular overcoverage causing the labrum to be trapped between the acetabulum and femoral head during extremes hip movements.

References

- 1. Leunig M, Ganz R (2005) Femoroacetabular impingement: a common cause of hip complaints leading to arthrosis. Unfallchirurg 108: 9-17.
- 2. Mardones R, Barrientos V, Nemtala F, Tomic A, Salineros M (2010) Pinzamiento femoroacetabular: Conceptos básicos en una nueva causa de dolor inguinal. Rev Med Chile 138: 102-108
- Clohisy JC, Baca G, Beaulé PE, Kim YJ, Larson CM, et al (2013) ANCHOR Study Group. Descriptive epidemiology of femoroacetabular impingement: a North American cohort of patients undergoing surgery. Am J Sports Med 41: 1348-56.
- 4. Fayad TE, Khan MA, Haddad FS (2013) Femoroacetabular impingement: an arthroscopic solution. Bone Joint J 95: 26-30.