

Medical Image

Title: Cytic Presentation of Lung Adenocarcinoma: A Rare Entity

Mathews M1*, Kumar A2, Awkwar N2 and Maroules M3

¹Department of Internal Medicine, St. Joseph's Regional Medical Center, New York Medical College, New Jersey, USA ²Hematology and Oncology Fellow, St. Joseph's Regional Medical Center, Seton Hall University, New Jersey, USA

³Department of Hematology and Oncology, St. Joseph's Regional Medical Center, Seton Hall University, New Jersey, USA

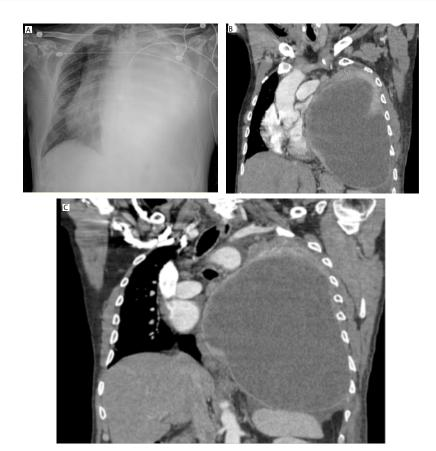

67 year old male presenting with worsening cough, hemoptysis, shortness of breath and weight loss over the last 6 months. He has a 50 pack year history of smoking tobacco, with no reported past medical history. Chest radiography showed a complete opacification of left lung with mediastinal shift to the right (Figure 1A). A computed Tomography of the chest disclosed a complex predominantly cystic lesion within the left hemithorax with mass effect on left upper quadrant visceral organs and mediastinal shift to the right (Figure 1B and 1C). Histopathological examination of the tissue sample obtained post pneumonectomy revealed a lung adenomacarcinoma of acinar type.