ISSN: 2376-0249

Vol 8 • Iss 2 • 1000739 February, 2021

Clinical-Medical Image

Hemophagocytosis Secondary to Sars-CoV-2 in a Young Patient Presenting with Acute Liver Failure

Sadasiva Reddy Challa

¹University of Maryland Medical Center, Midtown Campus, Baltimore, MD-21201, USA ²Department of Gastroenterology & Hepatology, University of Maryland Medical Center, Baltimore, MD-21201, USA

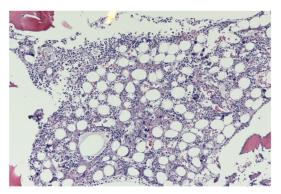

Figure 1: Bone marrow aspirate with diffuse macrophage infiltration.

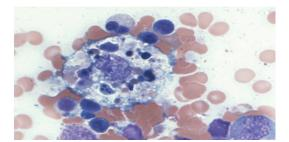

Figure 2: Macrophage with numerous engulfed nucleated and mature RBCs along with lymphoid cells, a classic histomorphology image of HLH.

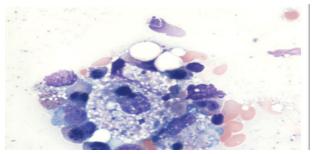

Figure 3: Pair of hemophagocytes attached to each other.

Clinical Image

A 24-year-old man presented with a 10-day history of fever and headache, progressing to shortness of breath, abdominal pain, abdominal distension, oliguria, and diarrhea. Physical examination was significant for scleral icterus, tachycardia, and diffuse abdominal tenderness with hepatosplenomegaly. Work up revealed platelets 55 K/mcL, AST 3128 units/L, ALT 1049 units/L, bilirubin 10 mg/dL, ferritin>50,000 mg/mL, fibrinogen 301 mg/dL, triglycerides 1152 mg/dL and peak INR of 3.4. A non-reactive SARS-CoV-2 RNA PCR resulted twice but he tested positive for CoV-2 antibody one month after presentation. Clinical suspicion of Hemophagocytic Lymphohistiocytosis (HLH) led to urgent bone marrow biopsy. Figure 1, bone marrow aspirate, showing hypocellularity for age (40%) with increased macrophage infiltration. Figure 2 demonstrates a single macrophage engulfing multiple nucleated erythroid progenitors, mature erythrocytes, and lymphoid cells. Figure 3 shows a pair of hemophagocytes attached to each other. He received early therapeutic intervention, per HLH-94 protocol with dexamethasone 10 mg/ m² IV daily for 14 days, IVIG 1 g/kg daily for 5 days, weekly etoposide infusion 75 mg/m² and ruxolitinib 10 mg oral twice daily. He improved clinically with complete resolution of liver associated abnormalities [1].

Keywords: Tachycardia; Hemophagocytic Lymphohistiocytosis

Citation: Challa SR, Madhurima K, Shetty K, Jakhete N (2021) Hemophagocytosis Secondary to Sars-CoV-2 in a Young Patient Presenting with Acute Liver Failure. Int J Clin Med Imaging 8:739.

Copyright: © 2021 Challa SR, et al. This is an open-access article distributed under the terms of the Creative Commons Attribution License, which permits unrestricted use, distribution, and reproduction in any medium, provided the original author and source are credited.

^{**}Corresponding author: Neha Jakhete, Department of Gastroenterology & Hepatology, University of Maryland Medical Center, 22 South Greene Street, Suite N8E28 Baltimore, MD-21201, USA, Tel: + 410-328-1358; E-mail: Njakhete@som.umaryland.edu

Declaration of Interests

The authors declare that they have no competing interests.

References

[1] Lin S, Li Y, Long J, Liu Q, Yang F, et al. (2016) Acute liver failure caused by hemophagocytic lymphohistiocytosis in adults: A case report and review of the literature. Medicine 95: 1-3.