

Clinical Image

Title: Incidental Finding of Mesothelioma after a Motor Vehicle Accident

Tariq Khurram¹, Lala Roshan¹, Khouzakoun¹, Somphanh¹, Farhangi Arezo¹ and Rana Fauzia¹

Department of Internal Medicine, Division of Hematology and Medical Oncology, University of Florida, USA



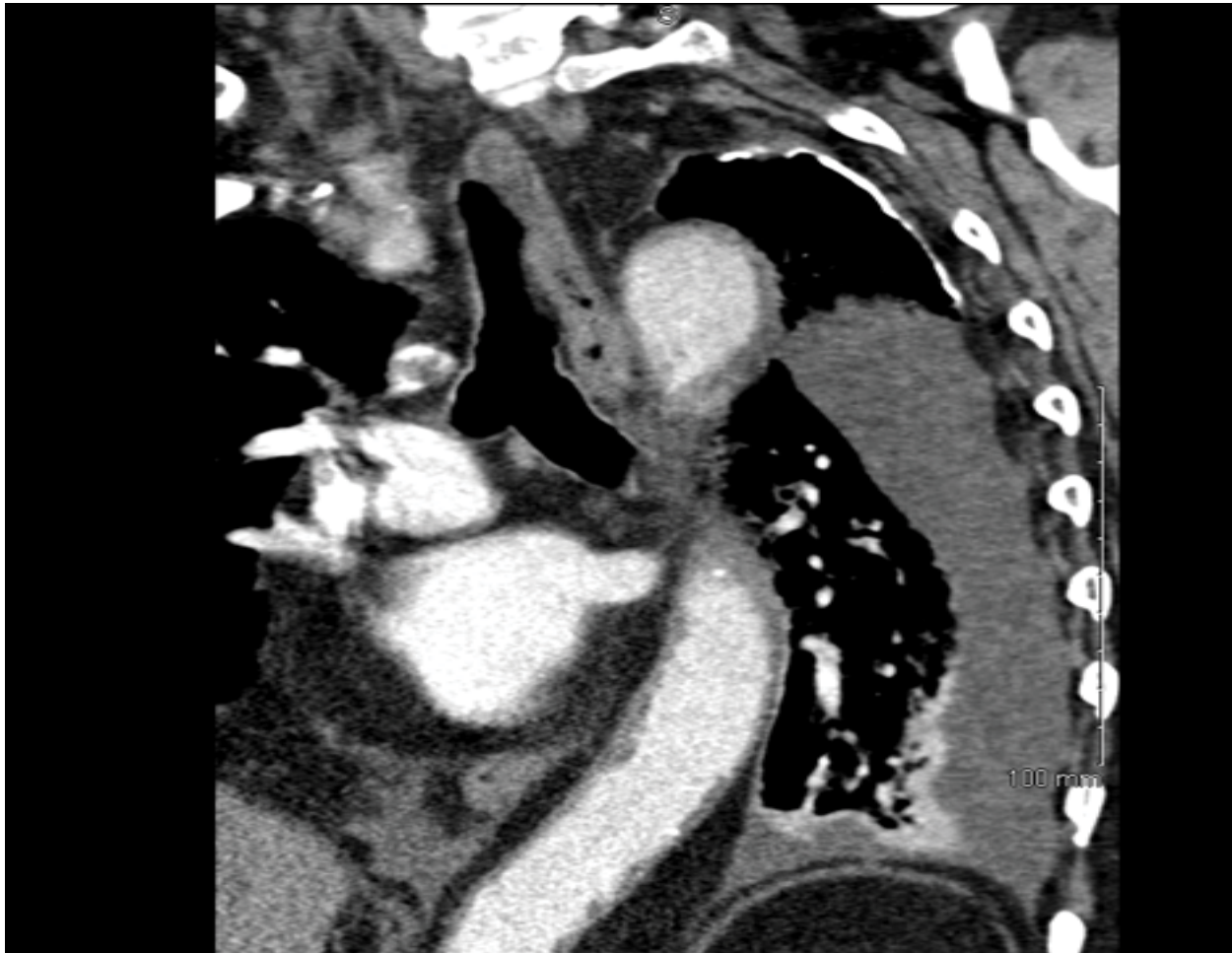

CTA Chest- The blue arrows point to the pleural calcification seen in this patient with asbestos exposure

Patient is a 76 year old male who suffered from severe asbestos exposure while working for the plumbing industry. He Presented to the emergency department after a motor vehicle accident and on workup was incidentally found to have bilateral pleural effusions and calcification of the pleura in the left lung consistent with Mesothelioma.