

**Title: Sever Crowding with Total Palatal Displace Permanent Lateral Incisors**

**Amal H. Abuaffan\***

*Department of Orthodontic, Pedodontics and Preventive Dentistry, University of Khartoum, Sudan*



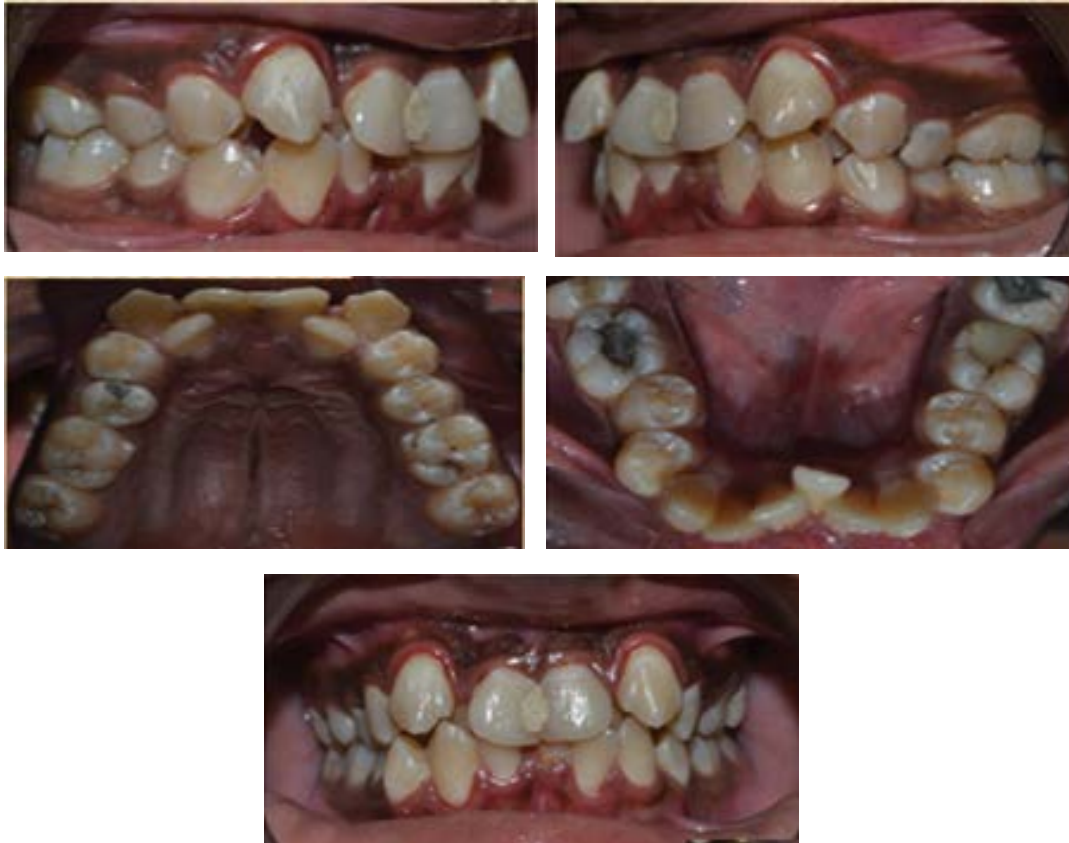

These intra oral views for 32 years old lady with:

Sever crowding in the upper and lower anterior and lateral segments.

Badly composite filling in the upper central incisors.

Amalgam filling in the posterior teeth.

\*Corresponding author: Amal H. Abuaffan, Department of Orthodontic, Pedodontics and Preventive Dentistry, University of Khartoum, Sudan, Tel: 00249912696035; E-mail: [amalabuaffan@yahoo.com](mailto:amalabuaffan@yahoo.com)

Copyright: © 2015 Abuaffan AH. This is an open-access article distributed under the terms of the Creative Commons Attribution License, which permits unrestricted use, distribution, and reproduction in any medium, provided the original author and source are credited.