

## International Journal of Clinical & Medical Imaging

## **Medical Image**

## **Title:** Sister Mary Joseph Nodule

## Lin RC, Wang CH\*, Chang KK, Mo LR and Kuo JJ

Department of Hepatogastroenterology, Tainan Municipal Hospital, Tainan, Taiwan



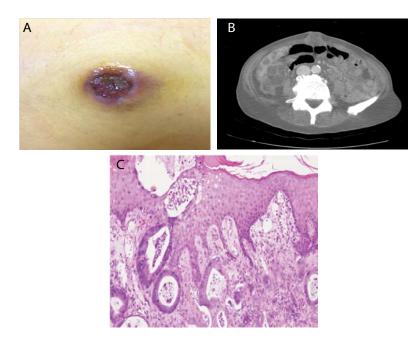

A 61 year-old male presented to the emergency department due to chest discomfort, weakness of 3 days' period. He had been alcohol dependence, which was quitted 2 years ago. He also noted unexplained body weight loss, yellowish skin, and lower legs edema. Physical examination revealed pale conjunctiva, icteric sclera, and an ulcerative tumor with necrotic appearance at the umbilicus (Figure A). Biochemical tests showed anemia and hyperbilirubinemia. Abdominal computed tomography revealed hepatic tumors, peritoneal carcinomatosis, and umbilical tumor (Figure B). Biopsy of the umbilical tumor was performed. Pathological result was metastatic adenocarcinoma (Figure C). The patient was seeking hospice and palliative care. Umbilical tumors, also known as Sister Mary Joseph nodule, may be the first sign of an underlying cancer or a recurrence of a previous cancer.

\*Corresponding author: Chun-Hsiang Wang, Department of Hepatogastroenterology, Tainan Municipal Hospital, 670, Chongde Road, Tainan, Taiwan, Tel: 886-6-2609926; Fax: 886-6-260635; E-mail: chunhsiangwang1@gmail.com **Copyright:** © 2015 Lin et al. This is an open-access article distributed under the terms of the Creative Commons Attribution License, which permits unrestricted use, distribution, and reproduction in any medium, provided the original author and source are credited.