ISSN: 2376-0249

Vol 10 • Iss 9 • 1000911, 2023

Clinical-Medical Image

Unilateral Bridge Coloboma of Iris – Rare Variety

Mallareddy Naga Vijay* and Sachin Daigavane

Department of Ophthalmology, Jawaharlal Nehru Medical College, Datta Meghe Institute of Higher Education and Research, Sawangi, Wardha, Maharashtra, India

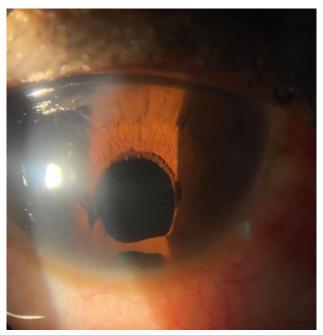

Figure 1: Slit lamp picture showing bridge of coloboma by iris tissue suggestive of bridge coloboma of iris.

Clinical-Medical Image

Coloboma is a defect which can affect various ocular tissues like eyelids, iris, lens, ciliary body, retina, choroid, optic nerve. Iris coloboma is typically located inferonasally can be unilateral or bilateral often associated with microphthalmia. Incidence of ocular coloboma is 0.5-2.2 cases per 10,000 live births can be inherited or sporadic in nature [1]. Types of iris coloboma include: Typical type where it occurs in the inferonasal quadrant due to defective closure of embryonic fissure. Atypical coloboma can be present anywhere other than inferonasal quadrant and the embryologic basis in unclear. Bridge variety of iris coloboma where coloboma is bridged by iris tissue making the pupil complete [2].

Keywords: Coloboma; Iris coloboma; Bridge coloboma of iris; Congenital defect

Conflict of Interest

No conflict of interest.

References

- [1] https://eyewiki.aao.org/Coloboma
- [2] https://eyerounds.org/atlas/pages/coloboma-of-iris-the-bridge-variety.html

Received: 03 September 2023, Manuscript No. ijcmi-23-112421; **Editor assigned:** 04 September 2023, Pre QC No. P-112421; **Reviewed:** 08 September 2023, QC No. Q-112421; **Revised:** 11 September 2023, Manuscript No. R-112421; **Published:** 18 September 2023, DOI:10.4172/2376-0249.1000911

*Corresponding author: Mallareddy Naga Vijay, Department of Ophthalmology, Jawaharlal Nehru Medical College, Datta Meghe Institute of Higher Education and Research, Sawangi, Wardha, Maharashtra, India; Tel: +91 9912991421; E-mail: mnvijaya97@gmail.com, drsachin391977@gmail.com

Citation: Vijay MN and Daigavane S. (2023) Unilateral Bridge Coloboma of Iris - Rare Variety. Int J Clin Med Imaging 10: 911.

Copyright: © 2023 Vijay MN, et al. This is an open-access article distributed under the terms of the Creative Commons Attribution License, which permits unrestricted use, distribution and reproduction in any medium, provided the original author and source are credited.